

## University of Dundee

### Forensic dentistry now and in the future

Manica, Scheila; Forgie, Andrew

*Published in:*  
Dental Update

*Publication date:*  
2017

*Document Version*  
Publisher's PDF, also known as Version of record

[Link to publication in Discovery Research Portal](#)

*Citation for published version (APA):*  
Manica, S., & Forgie, A. (2017). Forensic dentistry now and in the future. *Dental Update*, 44(6), 522-530.

#### General rights

Copyright and moral rights for the publications made accessible in Discovery Research Portal are retained by the authors and/or other copyright owners and it is a condition of accessing publications that users recognise and abide by the legal requirements associated with these rights.

- Users may download and print one copy of any publication from Discovery Research Portal for the purpose of private study or research.
- You may not further distribute the material or use it for any profit-making activity or commercial gain.
- You may freely distribute the URL identifying the publication in the public portal.

#### Take down policy

If you believe that this document breaches copyright please contact us providing details, and we will remove access to the work immediately and investigate your claim.



Scheila Manica

Andrew Forgie

# Forensic Dentistry Now and in the Future

**Abstract:** Forensic dentistry (odontology) deals with the examination, handling and presentation of dental evidence for the legal system. In the UK this work mainly involves criminal cases but in many other countries its remit also extends to civil litigation. There are four main aspects to forensic dentistry: single body identification, Disaster Victim Identification (DVI), age estimation and bite mark identification and analysis. This article provides a brief introduction to the topics and discusses potential future developments that aim to reduce the subjectivity in the analysis process and simplify presentation of evidence to non-dental parties.

**CPD/Clinical Relevance:** This article highlights ways that dental practitioners can assist legal investigations and, in particular, forensic dentists.

**Dent Update 2017; 44: 522-530**

Forensic dentistry is the application of dental knowledge in the service of criminal and civil laws.<sup>1</sup> Following the publication of a short article in 1897 describing the identification of victims of a fire in Paris by Dr Oscar Amoedo, who is considered to be 'the father of the forensic odontology',<sup>1,2</sup> this branch of dentistry started to develop. The importance of age estimation was highlighted in the industrial revolution with the Factories Acts of 1819<sup>3</sup> and 1844,<sup>4</sup> which determined that the minimum age to work was 9 years and 8 years, respectively, with age verified by a surgeon. The individuality of bite marks has been known for many centuries. William the Conqueror had the habit of securing

his mail with sealing wax imprinted with his bite to allow verification of authenticity of his documents: his anterior teeth were malaligned. In the UK, the 1948 Gorrings case is often considered to be the start of modern day bite mark analysis.<sup>5</sup>

## Single body identification

Identification of deceased individuals makes up the majority of work for forensic dentists, especially when identity is assumed, for example from personal belongings or circumstantial evidence. Dental identification is usually requested when a body is not suitable for viewing by the family or if there is difficulty in retrieving DNA. From a more practical perspective, dental identification is an excellent method, as teeth are very stable over time, being resilient to high temperature, trauma and variations in humidity and pressure. In addition, it is quick, accurate and relatively cheap. To establish identity, post-mortem (PM) dental remains are compared with ante-mortem (AM) dental records that can include dental charts, study casts, dental radiographs and photographs.<sup>6</sup>

While a relatively straightforward

process, there are many obstacles to establishing a dental identification. The availability and accuracy of AM records is a major determinant in the success of identification.<sup>7</sup> Many studies have surveyed dentists' awareness of this and a recent paper found that students are more likely to keep accurate dental records than dentists in practice.<sup>8</sup> Poor record-keeping is becoming less of a problem with the use of electronic patient records in developed countries, although a full glossary of the symbols and colours used is very useful and not often available to the forensic dentist. The electronic dental record also has the advantages of easy handling, transfer, and opens up the possibility of rapid communication in forensic cases related to identification overseas.<sup>9</sup> However, in developing countries, the quality of information recorded in notes may vary significantly.

Radiographs can assist the process of identification. Most well-resourced mortuaries should have access to intra-oral radiography and it is then a straightforward matter of duplicating the position and angulation of the ante-mortem radiograph to

**Scheila Manica**, DDS, MSc, PhD, Lecturer, Centre for Forensic and Legal Medicine, University of Dundee and **Andrew Forgie**, BDS, PhD, FDS(Rest Dent), RCS(Ed), FDS RCPS(Glasg), Senior Clinical University Teacher, Glasgow Dental Hospital and School, University of Glasgow, 378 Sauchiehall Street, Glasgow G2 3JZ, UK.



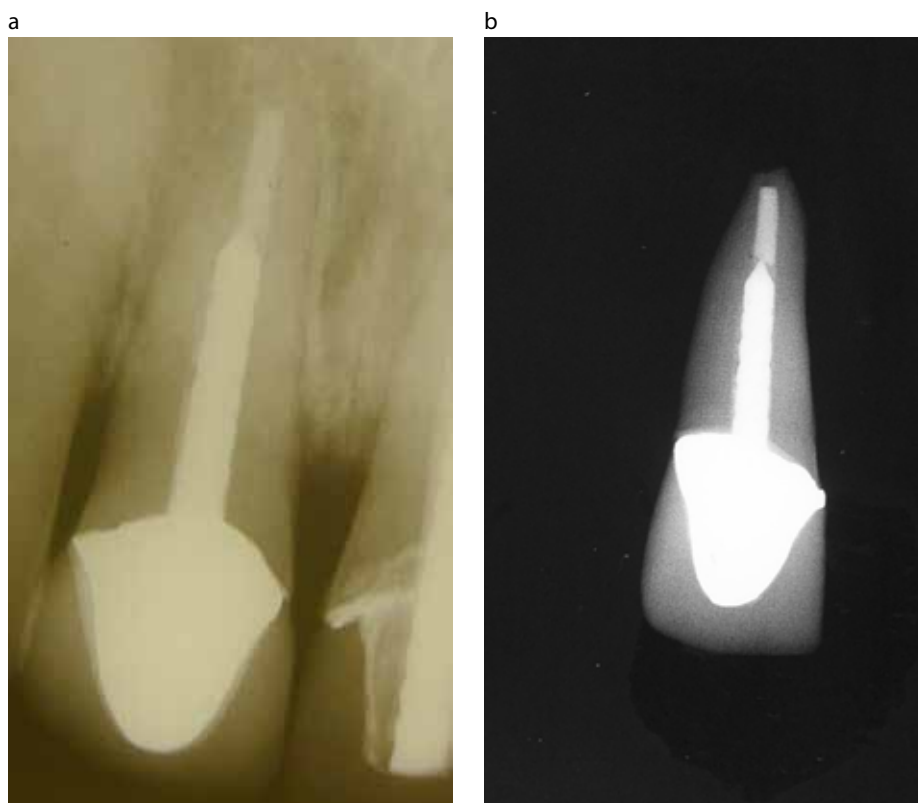

**Figure 1. (a)** Ante-mortem radiograph of post crown. **(b)** Post-mortem radiograph of tooth showing the same shape of metal structure and root-filling shape.

allow a comparison of the shape and size of restorations in the two radiographs<sup>10</sup> (Figures 1a and b). In circumstances where there are no restorations, identification is still possible through radiographic features such as pulp chamber anatomy, root shape and even bone trabeculae.<sup>11</sup> However, the reliability of this depends on the experience of the forensic dentist and the age of the AM radiograph.<sup>12</sup> Dental casts are also an excellent resource for identification as the body or casts of the victim can be compared to the AM models (Figures 2a and 2b). This allows morphometric analysis of the teeth and also a comparison of palatal rugae that are considered to be as unique as fingerprints and stable throughout adult life.<sup>13</sup> If no specific dental records are available, identification using photographs has been described.<sup>14,15</sup> However, the accuracy and reliability of this technique has not been established at a population level. With the reduction in dental experience of young people it is likely that this technique will become more important, especially with the widespread use of 'selfie' photographs which often focus on the smiling face.

If resources allow, dental materials can also provide clues to assist identification. Scanning Electron Microscope/Energy Dispersive X-ray Spectroscopy (SEM-EDXS) can be used to analyse restorative materials. Each material produces a unique spectrum allowing individual brands to be identified. SEM-EDXS has been used to identify the composition of a glass-ionomer filling which was then traced back to a prison where the restoration was placed.<sup>6</sup> Electron probe analysis has also been used to identify the material found in a wound as that of the porcelain from a fractured dental bridge, thereby linking the suspect and the victim.<sup>16</sup>

Even if the dental record cannot help with identification, teeth can be used as a source of DNA which is then compared to a known AM sample or to a relative.<sup>6</sup> DNA analysis has been increasingly used in human identification procedures since the development of genetics in the 80s.<sup>17</sup> The hard tooth tissues protect the pulpal DNA from external damage.<sup>17</sup> With severe body decomposition or skeletization, teeth may be the only feasible source of DNA, with the

dental hard tissues also able to be used for DNA extraction. Microscopic examination of teeth can confirm sex by the presence or absence of Y-chromatin and DNA analysis.<sup>6</sup>

### Clinical relevance in identification

Maintaining good notes is essential and would ideally include a full mouth charting:

- If sharing an electronic record a legend of the symbols and colours used in the pictorial dental chart is helpful.
- If asked for dental records also include all radiographs, casts, photographs and any other information that may be relevant such as letters of referral.
- If no ante-mortem information of any form is available, the forensic dentist may be asked to help with profiling. This situation is regularly found in cases when a body is recovered from the sea. If there are unusual dental features, a press release can be prepared asking dentists if they recognize the dental work. In some circumstances, a forensic dentist can estimate the age of the victim or the geographical region where the dental treatment was provided. Dental treatment styles vary across the globe and, whilst it is unlikely to be able to establish an identification, it may be of help to the police if the forensic dentist can suggest that the victim has had treatment abroad.

### Mass disasters

Dental identification is also applied in disasters with a large number of fatalities; disaster victim identification (DVI). DNA matching, friction ridge (fingerprint) matching and dental comparison are the three primary identification techniques, ie no other evidence is required to prove identity. Even with the increased awareness of DNA, dentistry still accounts for the vast majority of identifications. In many mass disasters, identification is more challenging because of the presence of body fragmentation, commingling and psychological stress.<sup>6</sup> The process of identification is identical to single body identification but the logistics are much more demanding, especially if the mass disaster is an 'open' disaster with no list of victims which would be available in a 'closed' disaster, such as an air crash where a passenger manifest is available. Computer



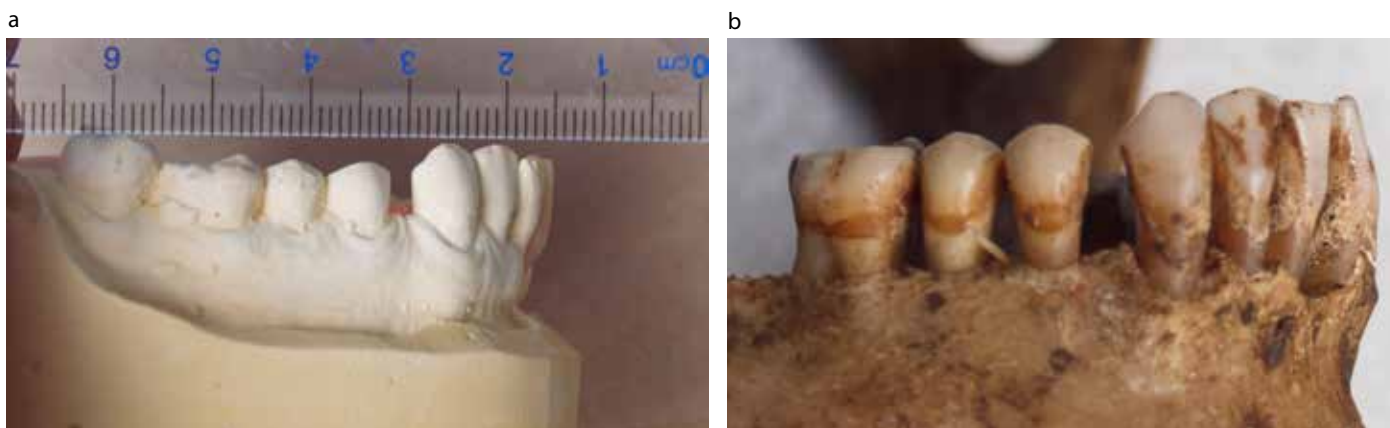

**Figure 2 (a)** Ante-mortem cast of suspected victim. **(b)** Mandible of victim. When compared, the shape, size of teeth and the space between LR3 and LR4 matched the cast so identity was established.



**Figure 3 (a)** A training exercise for DVI where a rail crash was simulated. **(b)** A temporary mortuary set up for the DVI scenario with different stations through which victims pass: fingerprint, personal belongings, medical examination, imaging and dental examination.

systems have been developed that assist with the administrative and identification processes. Plassdata ([www.plassdata.com](http://www.plassdata.com)) is a comprehensive DVI software package that has been adopted by Interpol as it replicates the paperwork of the Interpol DVI guide. It has various sections including DNA, friction ridge, personal belongings, medical and dental. All the information relating to each body and suspected victim is stored in the system. Ante-mortem and post-mortem findings can then be electronically searched, saving much manual work. It is important to highlight that the final identification decision is always made manually.

With the growing awareness about the importance of forensic

odontologists in DVI incidents, dental graduates are encouraged to train and be part of identification teams<sup>18</sup> (Figure 3). Many countries have established a DVI cadre who are trained in the use of plassdata, are experienced in dental identification and able to be deployed at short notice, often overseas, if nationals are killed abroad.

### Age estimation

Age estimation is important for many social reasons and forensic dentists are increasingly being asked to assist. Dental age estimation in children considers tooth development and is amongst the most reliable indicators for age estimation up to the age of 16 years. From 16–24 years, third

molar development can be assessed but there is significant variability and the accuracy is controversial.<sup>19</sup> In adults, age estimation is less precise and open to significant variation between individuals. The traditional dental changes that have been used are: secondary dentine formation, cementum deposition, root translucency and tooth wear.

In children, tooth development is determined genetically with only a small environmental contribution. Eruption dates are more variable and their use for age estimation is now limited.

The mass migration of refugees into developed countries is a current issue. In many cases the refugees are, or claim to be, children who hope to become asylum



seekers. For those minors without valid proof of age, methods of age estimation must be reliable and accurate, so that forgery claims can be avoided and genuine minors will

not be rejected. Most of them come from developing countries where patterns of dental maturation may differ due to genetics and nutritional status.<sup>20</sup> It is very challenging

to predict to what extent these factors influence the accuracy of age estimation but some researchers claim that diet has no effect on the timing of teeth formation,<sup>21</sup> especially as the tooth being examined is often the third molar, which exhibits high variation in development. Without an understanding of the population differences and the effect of various factors on growth of maturity indicators, some reference data to estimate age should be interpreted with caution. The most accurate method of age estimation of children is to compare tooth formation; crown and root formation against reference samples often controlled for sex and ethnicity. This is usually done radiographically using orthopantomograms (OPGs) and is a high profile area of controversy in the UK, with much debate between politicians and the profession. Most other countries in Europe advocate the use of radiographs for age estimation. However, this debate is outwith the scope of this article. Estimated age can be reported either as the mean age of development, with some measure of confidence required, or as a likelihood of the stage of tooth development being reached at a certain age. The method of age calculation is by comparing to an atlas of tooth development<sup>22</sup> (Figure 4) or by using a regression formula.

In adults, the large variability in the dental traits currently routinely used for age estimation means that accuracy is low. One technique that has a very high level of accuracy but that depends on expensive equipment and good laboratory support is aspartic acid racemization. During the course of ageing, L-forms of amino acids are transformed by racemization to the d-forms at a highly constant rate. The extent of racemization may be used to estimate the age of various tissues. Aspartic acid racemization analysis for the purpose of age estimation has been performed on both tooth enamel and crown dentine with analysis of crown dentine shown to yield more accurate age estimation than dental enamel.<sup>23</sup>

### Bite mark identification and analysis

Bite mark identification and analysis is the most contentious aspect of forensic dentistry owing to the subjectivity of the process and the consequences of an incorrect report. Human or animal bite



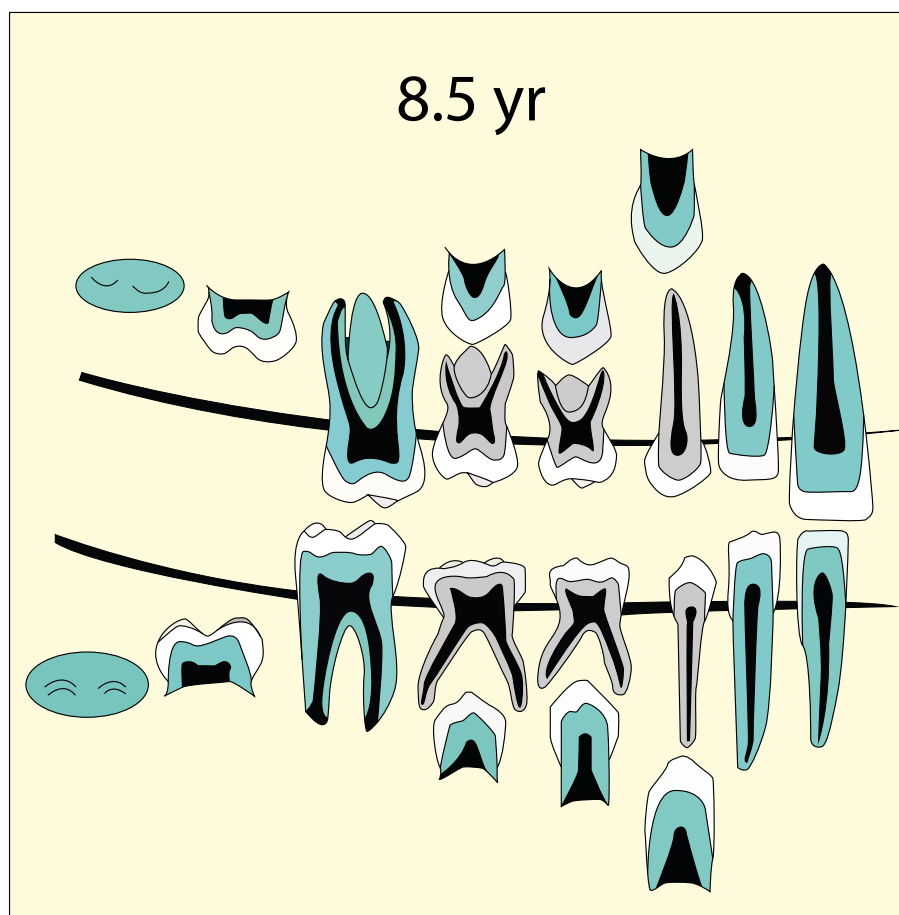

**Figure 4.** An example of an age image from the London Atlas of tooth development and eruption. A radiograph is examined and the closest image is considered to be the most likely age (courtesy of Professor Liversidge, Professor Hector and Dr AlQahtani).<sup>22</sup>



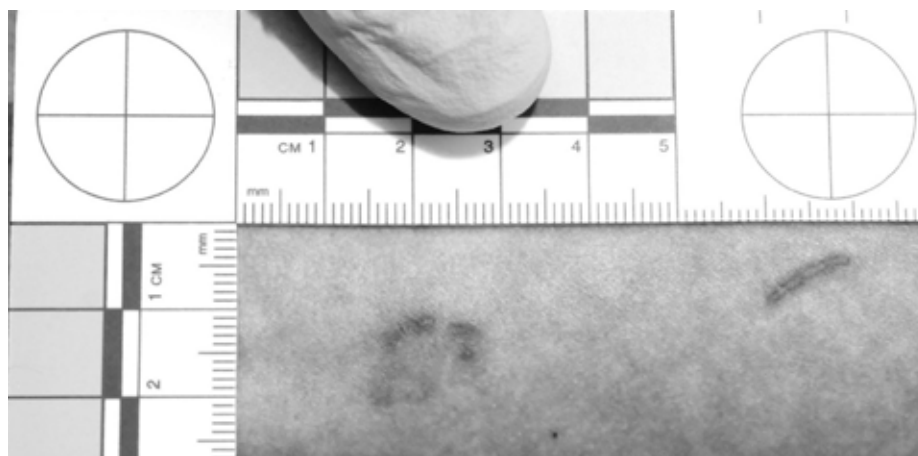

**Figure 5.** A suspected bite mark deemed not to be one.



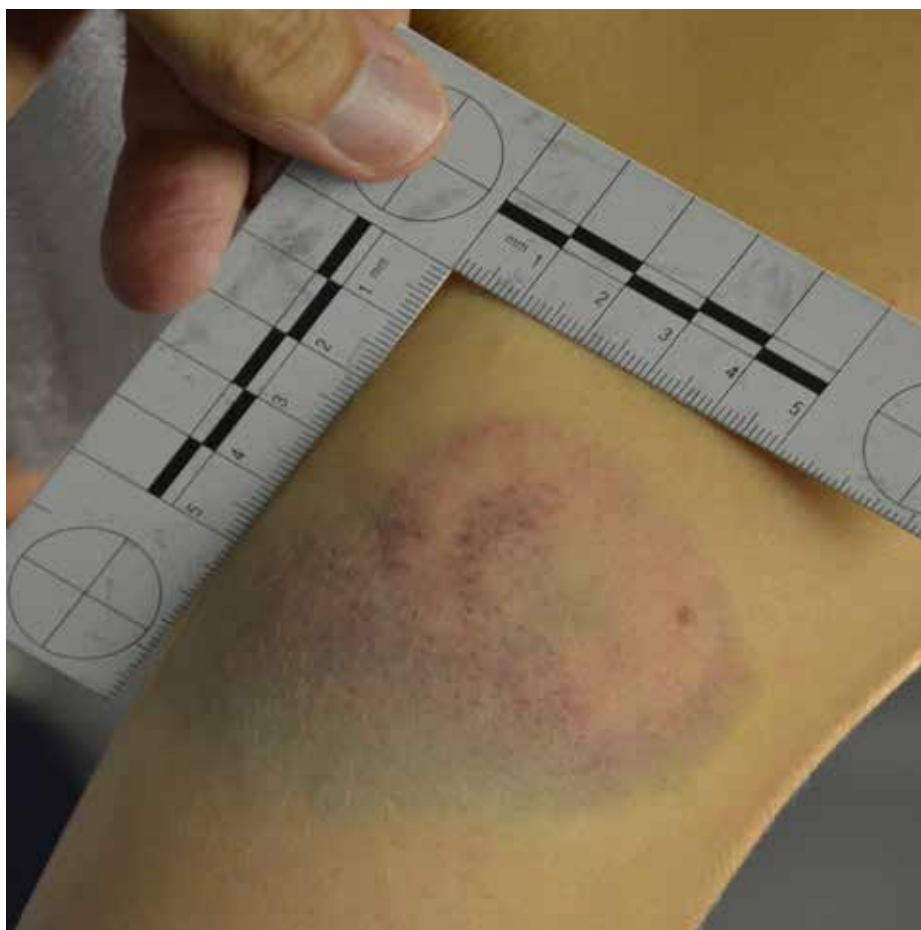

**Figure 6.** A human bite mark.

marks may be found on foodstuffs or upon the victim of an assault or manslaughter. There are two main questions relating to bite marks: does each dentition produce a unique mark and how accurately does the substrate (often human skin) reproduce the dentition that caused the bite mark? With modern computer 3-D analysis, and an accuracy threshold of 0.1 mm, it is possible to identify each arch amongst a group of arches. However, this level of accuracy is unlikely to be able to be achieved in bite mark analysis. To date, it has not been possible to model accurately how human skin reacts when it is bitten. Too many variables need to be defined including; elasticity of the tissue, orientation of the bite mark, whether it overlies muscle, bone or soft tissue, the bite force, age of the victim, any medical conditions or medications and rate of healing.

There are two stages with

this work: bite mark identification and subsequently bite mark analysis. 'Is this a bite mark?' is the first question that needs to be answered (Figure 5). If it is a bite mark, a decision has to be made as to whether it is caused by a human (Figure 6) or an animal (Figure 7) and if the bite mark is sufficiently clear to allow a comparison to be undertaken with the dental characteristics of the suspect's dentition.<sup>7</sup>

The use of Polymerase Chain Reaction (PCR), an enzymatic amplification of a specific DNA sequence, is routinely used to detect 'salivary' DNA deposited on bite marks.<sup>24</sup> DNA analysis has also had a significant effect on the admission of bite mark analysis in court. A number of rulings, which relied on bite mark evidence for conviction, have been overturned in the USA. Recent American reports are highly critical of the lack of scientific evidence supporting bite mark analysis.<sup>25,26</sup>

## Forensic dentistry in the future

Identification by dental means is a proven and validated technique that is well established. The reduction in caries, along with the increase in orthodontic treatment that produces an even smile, will make dental identification more challenging. The use of 3-D imaging, facial and dental scanning and the increased use of 'selfie' images are avenues that have the potential to address these issues.

Much of the research currently taking place in forensic dentistry is focused on improving the accuracy of age estimation, especially around the child/adult threshold ages (16–21 years). Many studies are developing reference groups for different ethnicities throughout the world. This is improving the accuracy, but the holy grail of a highly accurate and reliable method has not been identified and it is likely that such a method will come from a chemical or DNA source rather than dental sources.

Bite mark analysis needs to be developed in a more objective manner if it is to continue to be admissible in court. Continued development of 3-D imaging, ultra-violet and infra-red photographic techniques look promising. Digital processing of images is taking away some of the subjectivity and computer algorithms have promise in bite mark identification and comparison. However, the ability to explain the evidence to a jury in an understandable manner continues to be challenging. Witness training in public engagement and clear speaking already helps and the use of computer imaging, including 3-D rendering, is being developed. The genotype composition of oral bacteria can also be used for identification and may help in bite mark cases by proving it was saliva that left the suspect's DNA. The human oral cavity has a large combination of bacterial flora that can be unique to individuals and transferred during the act of biting.<sup>8</sup> Emerging technologies enhance the unbiased efficacy and speed of analysis and might also reduce cost.

There is discussion about the introduction of this subject into the Bachelor of Dental Surgery (BDS) curriculum in a number of countries, as dental practitioners should have a proper knowledge of forensics for handling the medico-legal cases in their future practices.<sup>27</sup> However, this is complicated at an international level because



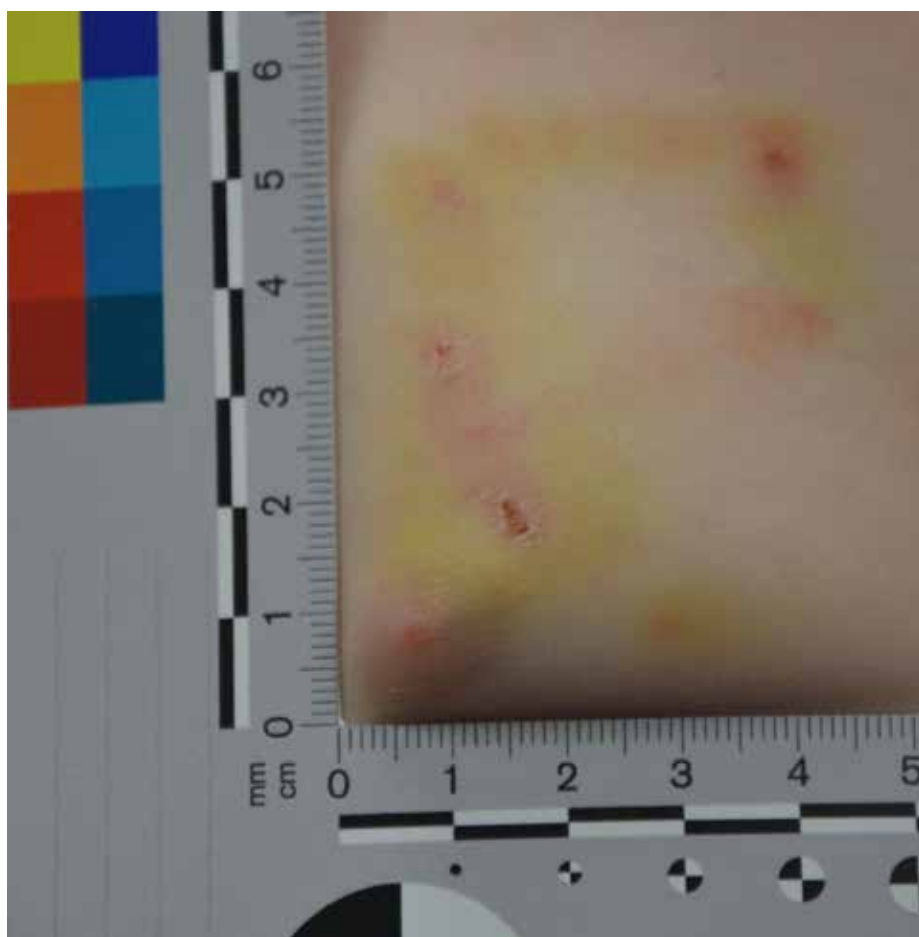

**Figure 7.** A dog bite.

of the lack of quality control in education. Moreover, forensic dentistry is a particularly complex topic for dentists, many of whom are not prepared to deal with death so closely. Therefore, it would seem sensible to train people at a postgraduate level where it is more likely to be able to achieve some form of agreement of what topics and protocols need to be taught. This will need a review of existing guidelines which need to be based on experience and best practice until research provides evidence on the efficacy of different procedures, enabling professionals to reach a well-founded decision in a rigorous and structured way.<sup>28</sup> Forensic dentists are not obliged to deliver a defined result but are obliged to be conscientious, prudent and unbiased.<sup>28</sup>

## Conclusion

Forensic dentistry can be

intellectually rewarding but the decisions made can have significant social consequences, especially when dealing with evidence in criminal cases, such as child abuse or sexual assaults or when identifying multiple victims. The unpredictable timing of the work makes it difficult to fit into a normal clinical routine, meaning that it is often done at night, lunchtimes or at the expense of regular patients. Very few dentists have a full-time forensic role and research opportunities are limited due to the funding of this work on a case-by-case basis by the authorities. In addition, the nature of the work makes it difficult to design robust scientific studies using real cases which do not affect the process of justice and maintain the necessary respect for the subjects.

Whilst forensic dentistry continues to be strengthened by technological advances, improved materials and modern methodologies, it is interesting

to note the similarity in day-to-day work between now and 50 years ago. An analysis of the successes and errors of the past are helping to upgrade the rigour of forensic dentistry. With lively debate amongst forensic dentists about methodologies, training and validation, along with the increasing research evidence, forensic dentistry is addressing the challenges of the 21st century.

## References

1. Balachander N, Aravindha Babu N, Jimson S, Priyadharsini C, Masthan KMK. Evolution of forensic odontology: an overview. *J Pharm Bioallied Sci* 2015; **7**: S176–S180.
2. Bruce-Chwatt RM. A brief history of forensic odontology since 1775. *J Forensic Leg Med* 2010; **17**: 127–130.
3. 1819 *Cotton Mills and Factories Act* (59 Geo. III c66).
4. 1844 *Factory Act of 1844* (7 & 8 Vict c15).
5. Taylor D. The law and the dentist. *Br Dent J* 1963; **114**: 389–392.
6. Pretty IA, Sweet D. A look at forensic dentistry – Part 1: The role of teeth in the determination of human identity. *Br Dent J* 2001; **190**: 359–366.
7. Avon SL. Forensic odontology: the roles and responsibilities of the dentist. *J Can Dent Assoc* 2004; **70**: 453–458.
8. Waleed P, Baba F, Alsulami S, Tarakji B. Importance of dental records in forensic dental identification. *Acta Inform Med* 2015; **23**: 49–52.
9. Shanbhag VKL. Significance of dental records in personal identification in forensic sciences. *J Forensic Sci Med* 2016; **2**: 39–43.
10. Chiam S. A note on digital dental radiography in forensic odontology. *J Forensic Dent Sci* 2014; **6**: 197–201.
11. Sholl SA, Moody GH. Evaluation of dental radiographic identification: an experimental study. *Forensic Sci Int* 2001; **115**: 165–169.
12. Wenzel A, Richards A, Heidmann J. Matching simulated antemortem and postmortem dental radiographs from human skulls by dental students and experts: testing skills for pattern recognition. *J Forensic Odontostomatol* 2010; **28**: 5–12.
13. Almeida MA, Phillips C, Kula K, Tulloch C. Stability of the palatal rugae as landmarks for analysis of dental casts. *Angle Orthod* 1995; **65**: 43–48.

14. De Angelis D, Cattaneo C, Grandi M. Dental superimposition: a pilot study for standardising the method. *Int J Legal Med* 2007; **121**: 501–506.
15. Silva RF, Pereira SD, Prado FB, Daruge E 2nd, Daruge E. Forensic odontology identification using smile photograph analysis – case reports. *J Forensic Odontostomatol* 2008; **26**: 12–17.
16. Moody GH, Busuttil A, Hill PG. A common origin for dental porcelain derived from an accused's hand and the deceased victim of an assault. *Int J Legal Med* 1992; **105**: 179–183.
17. Gupta B, Datta S, Datta P. Application of molecular biology in forensic dentistry. *Ind J Forensic Odontol* 2012; **5**: 105.
18. Krishan K, Kanchan T, Garg AK. Dental evidence in forensic identification – an overview, methodology and present status. *Open Dent J* 2015; **9**: 250–256.
19. Singh N, Grover N, Puri N, Singh S, Arora S. Age estimation from physiological changes of teeth: a reliable age marker? *J Forensic Dent Sci* 2014; **6**: 113–121.
20. Cole TJ. The evidential value of developmental age imaging for assessing age of majority. *Ann Hum Biol* 2015; **42**: 379–388.
21. Elamin F, Liversidge HM. Malnutrition has no effect on the timing of human tooth formation. *PLoS ONE* 2013; <https://doi.org/10.1371/journal.pone.0072274>
22. AlQahtani SJ, Liversidge HM, Hector MP. Atlas of tooth development and eruption. *Am J Phys Anthropol* 2010; **142**: 481–490.
23. Alkass K, Buchholz BA, Ohtani S, Yamamoto T, Druid H, Spalding KL. Age estimation in forensic sciences: application of combined aspartic acid racemization and radiocarbon analysis. *Mol Cell Proteomics* 2010; **9**: 1022–1030.
24. Silva RHA, Musse JdeO, Melani RFH, Oliveira RN. Human bite mark identification and DNA technology in forensic dentistry. *Braz J Oral Sci* 2006; **5**: 1193–1197.
25. National Academies of Sciences, Engineering, Medicine. Strengthening forensic science in the United States: a path forward. Washington DC: The National Academies Press, 2009. <https://www.nap.edu/read/12589>
26. President's Council of Advisors on Science and Technology (PCAST). Forensic Science in Criminal Courts: Ensuring Scientific Validity of Feature-Comparison Methods 2016 [https://www.whitehouse.gov/sites/default/files/microsites/ostp/PCAST/pcast\\_forensic\\_science\\_report\\_final.pdf](https://www.whitehouse.gov/sites/default/files/microsites/ostp/PCAST/pcast_forensic_science_report_final.pdf)
27. Singh NN, Gowhar O, Ain TS, Sultan SS. Exploring trends in forensic odontology. *J Clin Diagn Res (JCDR)* 2014; **8**: ZC28–ZC30.
28. Vermeylen Y. Guidelines in forensic odontology: legal aspects. *Forensic Sci Int* 2006; **159**(Suppl): S6–S8.

## TRIOS® Approved for Invisalign® Case Submission



### CT Dent now offer a **complete referral service** for Invisalign® case submissions:

- Panoramic and Lateral Cephalometric X-Rays
- Full Trios® CAD/CAM scans
- High quality facial images

#### Advantages:

- Invisalign® cases submitted using CAD/CAM have reported fewer fit issues than those submitted using traditional vinyl polysiloxane impressions.
- Cases started with a CAD/CAM scan are typically processed 50% faster than cases using traditional impressions.
- There are 10x fewer rejections with CAD/CAM scans compared to traditional impressions.

\*Available at our London scanning centre.



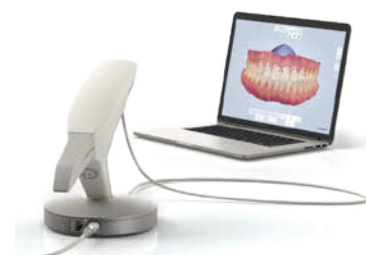

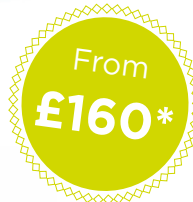

**CTdent**  
DENTAL IMAGING CENTRE

London | Birmingham | Manchester | Bristol | Nottingham | Leeds



Register today at  
[www.ct-dent.co.uk](http://www.ct-dent.co.uk)