

University of Dundee

Neurovasculature of high and low tie ligation of the inferior mesenteric artery

Campbell, Amy; MacDonald, Angus; Oliphant, Raymond ; Russell, David ; Fogg, Quentin A.

Published in:
Surgical and Radiologic Anatomy

DOI:
[10.1007/s00276-018-2092-3](https://doi.org/10.1007/s00276-018-2092-3)

Publication date:
2018

Licence:
CC BY

Document Version
Publisher's PDF, also known as Version of record

[Link to publication in Discovery Research Portal](#)

Citation for published version (APA):
Campbell, A., MacDonald, A., Oliphant, R., Russell, D., & Fogg, Q. A. (2018). Neurovasculature of high and low tie ligation of the inferior mesenteric artery. *Surgical and Radiologic Anatomy*, 40(12), 1343-1348.
<https://doi.org/10.1007/s00276-018-2092-3>

General rights

Copyright and moral rights for the publications made accessible in Discovery Research Portal are retained by the authors and/or other copyright owners and it is a condition of accessing publications that users recognise and abide by the legal requirements associated with these rights.

- Users may download and print one copy of any publication from Discovery Research Portal for the purpose of private study or research.
- You may not further distribute the material or use it for any profit-making activity or commercial gain.
- You may freely distribute the URL identifying the publication in the public portal.

Take down policy

If you believe that this document breaches copyright please contact us providing details, and we will remove access to the work immediately and investigate your claim.



Neurovasculature of high and low tie ligation of the inferior mesenteric artery

Amy Campbell^{1,3} · Angus Macdonald² · Raymond Oliphant² · David Russell¹ · Quentin A. Fogg¹

Received: 28 January 2018 / Accepted: 10 August 2018
© The Author(s) 2018

Abstract

Purpose Controversy exists as to whether a high or low tie ligation of the inferior mesenteric artery (IMA) is the preferred technique in surgeries of the left colon and rectum. This study aims to contribute to the discussion as to which is the more beneficial technique by investigating the neurovasculature at each site.

Methods Ten embalmed cadaveric donors underwent division of the inferior mesenteric artery at the level of the low tie. The artery was subsequently ligated at the root to render a section of tissue for histological analysis of the proximal (high tie), mid and distal (low tie) segments.

Results Ganglia observed in the proximal end of seven specimens in the sample imply that there would be disruption to the innervation in a high tie procedure.

Conclusion This study suggests that a high tie should be avoided if the low tie is oncologically viable.

Keywords High tie · Low tie · Inferior mesenteric artery · Neurovasculature · Histology

Introduction

The inferior mesenteric artery (IMA) has been the centre of great debate in the world of colorectal cancer surgery since two opposing techniques for resection were proposed over 100 years ago [1, 2]. Despite a large volume of academic research investigating a variety of relevant aspects including anastomotic perfusion [3], autonomic innervation [4] and long-term morbidity and mortality rates [5], controversy still exists as to which is the preferred technique; currently there is wide variation in surgical practice.

Surgery that includes high tie of the IMA is generally considered to have taken place when the IMA is resected at its origin with the abdominal aorta. However, this is the cause of some debate as a minority of the surgical literature

refer to high tie as ‘about 1 cm from its [the IMA] origin’ [6]. For the purpose of this study, high tie is considered to be the ligation of the IMA at the origin with the aorta i.e., flush with the aorta. Proponents of this technique have argued that it is more beneficial from an oncological perspective as it ensures complete resection of all malignant lymph nodes around the IMA and allows improved accuracy of tumour staging [7, 8]. Other reported advantages include improved 5-year survival [9], though this has been disputed [5]. Population-based studies have also shown that there is no increased risk of anastomosis leakage following high tie ligation [10], though this does not appear to be true for those patients with increased cardiovascular risk factors [11].

Similarly, there is conflicting classifications of the low tie ligation ranging from ‘the level of the superior rectal artery’ [12] to simply ‘below the origin of the left colic artery’ [5]. In fact, significant and frequent anatomical variation in the division of the IMA has been evidenced which may be part of the reason a consensus has not been reached on definition [13]. This study goes on to argue that the anatomical variation discovered is evidence that high tie should be considered the ‘only relevant procedure’ in cases of colorectal neoplasm where it is vital to ensure complete lymphadenectomy.

For the purpose of this study, low tie is considered to be at the level of the superior rectal artery, just distal to

✉ Amy Campbell
amy.campbell5@nhs.net

¹ Laboratory of Human Anatomy, School of Life Sciences, University of Glasgow, Glasgow, UK

² Department of Surgery, Monklands District General Hospital, Monkscourt Avenue, Airdrie, North Lanarkshire ML6 0JS, UK

³ University of Dundee, School of Medicine, Ninewells Hospital and Medical School, Dundee DD1 9SY, UK

the origin of the left colic artery. Advocates of the low tie technique state that it carries an understandable reduction in intra- and post-operative complications by ligating a distance away from the abdominal aorta [6]. However other findings suggest that the low tie procedure causes more blood loss to the patient, on average, despite reduced operating times [14]. With regards to perfusion, the low tie is argued to result in a significant increase in blood flow ratio supplying the anastomosis. This is due to blood being supplied through both the marginal artery (of Drummond) and the left colic artery in a low tie, while with the high tie the anastomosis is completely reliant on the marginal artery (of Drummond) alone [12]. These findings are consistent with a recent publication which states that high tie ligation may be related to proximal bowel necrosis [15].

Further considerations of this study include the sacrifice of autonomic nerves in high and low tie procedures. Based on current anatomical understanding these are believed to be of the superior hypogastric sympathetic plexus which, when damaged due to atherosclerotic disease, have been found to cause impotence in 90% of males [16]. More recently, these have been found to be related not only to sexual function but to urinary incontinence in surgery for rectal cancers [17]. A 2006 study found that, with regards to surgical preservation of autonomic nerves, the origin is the only safe site for ligation [4], but many published works disagree with this finding [18–20]. Establishing the current level of relevant knowledge on the anatomy and innervation of this plexus and the nerves that it projects can be used as a base upon which further investigations can be built.

Therefore, the aim of this study is to describe the neurovasculature at the levels of the high and low tie ligations.

Materials and methods

Twelve embalmed cadaveric donors (male $n=4$, female $n=8$; mean age 84.8 years) were the subject of the current study. Ethical approval for the project was granted by the Lead Licence Holder, under the terms of the Anatomy Act (1984) and the Human Tissue (Scotland) Act 2006. Two donors were immediately excluded due to previous abdominal laparoscopic surgery deforming the anatomy in the region of the IMA. The abdomen was opened and the IMA located and divided at putative level of low tie by a local consultant colorectal surgeon and surgical registrar experienced in colorectal surgery (now also a consultant colorectal surgeon). Blunt dissection of abdominal fascia and mesorectum exposed the bifurcation of the abdominal aorta and, superiorly, the origin and branches of the IMA (Fig. 1). Photographs of each specimen were taken with a digital camera (Canon EOS 5D, Japan).

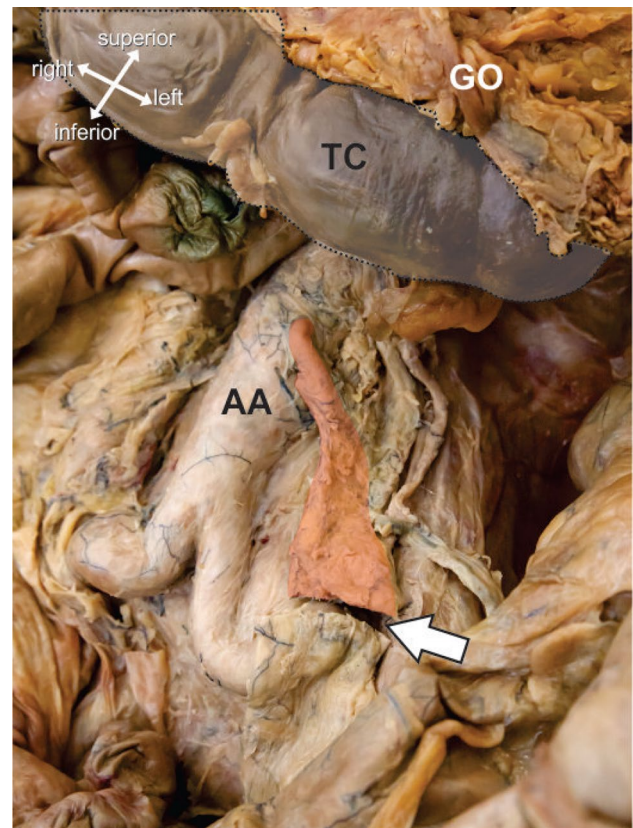

Fig. 1 Anterolateral view of the abdomen. The greater omentum (GO) and transverse colon (TC) have been retracted superiorly. The mesentery (not shown) and posterior parietal peritoneum (PP) have been reflected laterally. The inferior mesenteric artery and supporting tissues (red) was isolated from its branching point from the abdominal aorta (AA), sectioned at a level appropriate for a low tie (arrow). (Color figure online)

In each cadaver, the IMA was removed at origin (Fig. 2) and photographs were repeated. The remaining tissue was then divided into 10 mm sections. Wax embedding of these sections from distal to proximal was followed by microtome sectioning, staining with Masson's Trichrome and analysis using a light microscope (Zeiss Axioskop, Germany) and digital capture software (Zeiss Axiovision, Germany).

Results

During histological analysis, a large volume of autonomic ganglia were noted at the proximal end of seven specimens (70%; Fig. 3) which can be considered to have been sacrificed in high tie ligation.

The ganglia noted in one specimen (10%) were comparable in size to the inferior mesenteric vein. In the mid and distal section of eight specimens (80%), the nerve distribution was found to be that of the *nervi vascularis*, which are

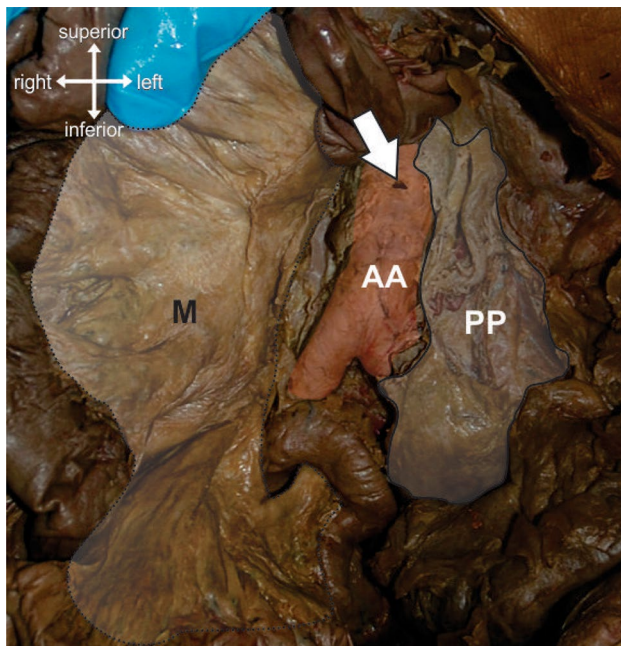

Fig. 2 Anterior view of the abdomen. The mesentery (M) has been reflected laterally and the posterior parietal peritoneum (PP) sectioned to reveal the abdominal aorta (AA). The inferior mesenteric artery has been removed from its branching point (arrow). (Color figure online)

the circumferential nerves around the blood vessels. This was not true, however, in one specimen (10%), as large ganglia were found in both the mid and distal sections (Fig. 4).

The respective length of each specimen is detailed in Table 1. The length of removed specimens ranged from 1.4 to 6.8 cm with a mean length of 3.4 cm.

Discussion

A number of published studies argue that the main benefit of ligating the IMA at the origin is that this ensures complete resection of malignant tissue [3, 8]. In the current study, no noticeable nodular lymph tissue over and above the lymphatics was observed throughout histological analysis of the neurovasculature. This is most likely due to the fact that the sample population did not have colorectal disease and as a result enlarged nodular lymph tissue was not observed in the neurovasculature of the IMA. Further studies may wish to look at individuals, such as those excluded in the current study, who have been diagnosed with colorectal cancer. In these studies, the lymph tissue in the region between the high and low tie may be quantified and compared against a control sample of individuals who do not have any colorectal malignancy. As such, further investigation into whether or

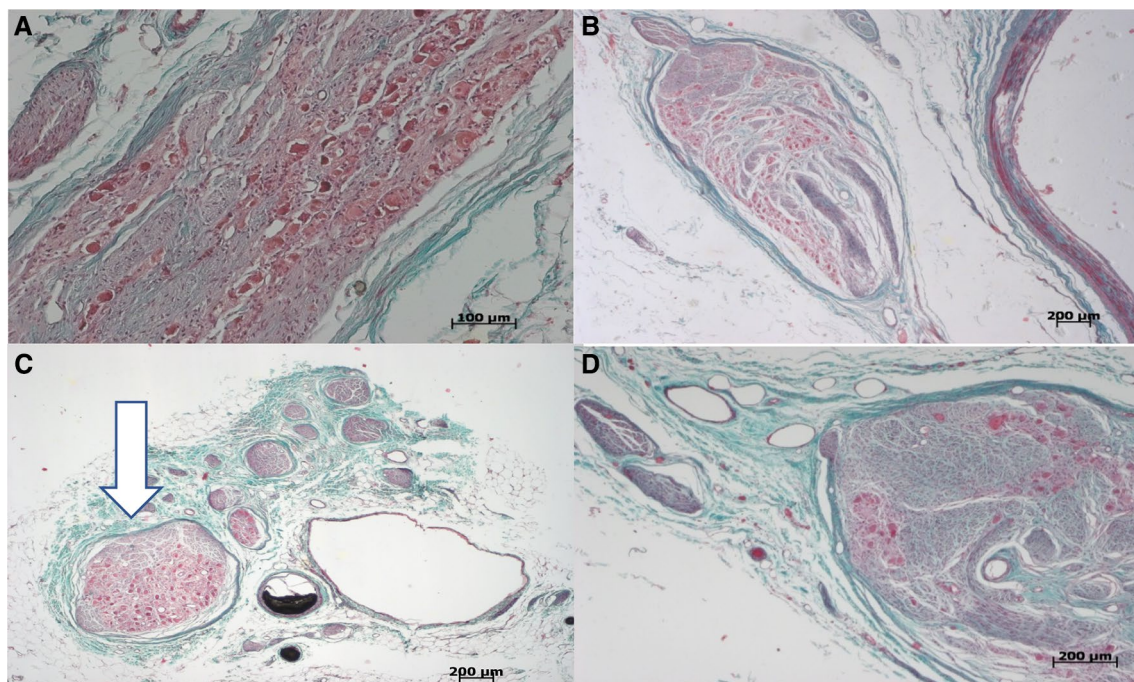

Fig. 3 Ganglia observed at proximal portion of IMA in a selection of specimens. **a** Specimen number 1 demonstrating ganglia at proximal portion of IMA, **b** specimen number 2 demonstrating ganglia at proximal portion of IMA, **c** specimen number 3, demonstrating ganglia at

proximal portion of IMA comparable in size to adjacent inferior mesenteric vein (arrow); **d** specimen number 4, demonstrating ganglia at proximal portion of IMA. Masson's Trichrome. (Color figure online)

Fig. 4 Ganglia observed in IMA sections of specimen 2. **a** Mid section, **b** distal section

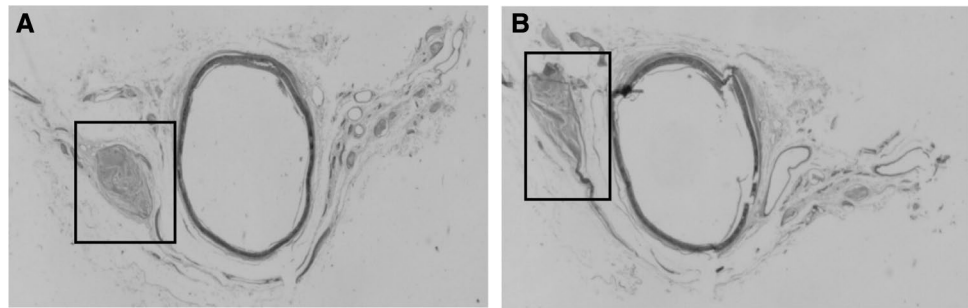

Table 1 Respective length of each specimen taken from the root of the abdominal aorta to level of low tie

Specimen number	1	2	3	4	5	6	7	8	9	10
Length	6.8 cm	3.9 cm	2.0 cm	1.4 cm	2.35 cm	4.4 cm	3.6 cm	2.4 cm	2.6 cm	4.7 cm

not the high tie is in fact the most beneficial technique from an oncologically viable perspective may be carried out.

The median age of the sample population (89.5 years) and that of a patient undergoing colorectal cancer surgery in the local area (69.1 years) [21] are similar enough that the sample population can be considered realistic. The elderly age of patients at diagnosis also raises some concerns with regards to co-morbidities, such as disease of the arteries, which may result in the anatomy of the vasculature being disrupted. Patients with severe stenosis or abdominal aortic occlusion may result in lower limbs being supplied by a collateral circulation from the IMA and its branches without which, irreversible lower limb ischaemia can occur [22]. However, no evidence of this was found in the present study.

The current study suggests that when considering the neurovasculature, the low tie is the preferred method in order that the autonomic ganglia observed are not unnecessarily sacrificed in cases where there is not obvious lymph involvement in and around the IMA. The discovery of unconvincing *nervi vascularis* in the mid and distal section of one specimen may be attributed to the fact that the individual in question had had a previous tumour in the upper abdomen which had caused the aortic bifurcation and the surrounding anatomy to become orientated to the right and as a result the anatomy was not what was expected in an average individual. The decision was taken to include this donor as, unlike in the two excluded specimens, the region of the IMA was unaffected by the superior growth. Similarly, the section taken for histology sampling from another donor was much shorter (1.4 cm compared to a 4.35 cm average of the other specimens). This could be attributed simply to surgical and anatomical variation. Damage to these ganglia, which act as junctions between the superior hypogastric plexus and the inferior hypogastric plexus supplying the abdominal and pelvic viscera, may be associated with visceral pain. However, there is currently no literature which suggests that

this is a common complaint following colorectal resection. The supply of the hypogastric plexus to the pelvic viscera seems to be the cause of more interesting complications of nerve damage after surgery. Damage to this nerve plexus has been associated with erectile dysfunction in males [23]. Given the median age of patients at diagnosis is over 70 years [24] these individuals are perhaps less likely to report issues concerning sexual difficulties. In surgeries for benign disease, such as diverticular disease or inflammatory bowel disease, which typically present in males at a much younger age (29.5 years in Crohn's Disease) [25], the IMA is not divided and the tie is taken much further from the abdominal aorta to avoid severing nerves which could damage sexual function, this is evidenced by findings that 11% of men undergoing surgery to treat inflammatory bowel disease report sexual dysfunction in comparison to 50% of subjects being treated for cancer [23]. The pelvic splanchnic nerves, which are responsible for urinary continence and erectile function at vertebral levels S2–S4, track anteriorly and laterally to join the inferior hypogastric plexus anteriorly. This union occurs lower than the level of the origin of the IMA and it is unlikely that these nerves are damaged outright in high tie ligation despite studies which suggest that urinary incontinence and erectile dysfunction are affected together or not at all [17]. Operatively, these nerves are more likely to be damaged during rectal mobilisation in the pelvis and this would occur in either high or low tie patients. Meanwhile female sexual function, and indeed dysfunction, being a less visually apparent failure, has resulted in poor classification in the literature and anecdotal stories from surgeons which suggest that women are much less likely to return with complaints of this nature in clinics.

The authors recognise the limitations of this study in relation to its anatomical correctness. However, as we know now that overall survival is dependent, as much on co-morbidity (cardiac, renal and respiratory function) as on issues of

quality of life which are gaining a greater profile. Our study could be repeated in the clinical/operative setting where an accurate record of anatomy, pathology and function could be undertaken.

The fact that over 16% of the original sample population had to be excluded due to previous intestinal surgery highlights the importance of the research into finding a protocol for what is an increasingly common surgery. In comparison to much of the literature, this study was multifactorial and considered not only the vasculature but also the relevant innervations. The current study supports the low tie technique in oncologically appropriate cases as discovery of ganglia at the root of the IMA highlights the sacrifice of autonomic innervations with high tie ligation. It has been suggested that the debate on the level of ligation of the IMA will not be resolved until, amongst others, the preoperative anatomy can be properly evaluated [26]. The current study helps to progress this debate not least because it highlights a clear anatomical variation in the length of the inferior mesenteric artery from high to low tie between specimens which, as described, ranged from 1.4 to 6.8 cm. To date, this is the first study to highlight this anatomical variation and future work investigating how this may relate to the quantity of lymph nodes in the area and subsequent disease outcomes, would be of interest.

Author contributions AC—Protocol/Project development, data collection, data analysis, manuscript writing/editing; RO—Data collection, manuscript writing/editing; AM—Protocol/Project development, data collection, manuscript writing/editing; DR—Data collection, data analysis, manuscript writing/editing; QF—Protocol/Project development, data collection, data analysis, manuscript writing/editing.

Compliance with ethical standards

Conflict of interest The authors have no conflicts of interest to disclose.

Open Access This article is distributed under the terms of the Creative Commons Attribution 4.0 International License (<http://creativecommons.org/licenses/by/4.0/>), which permits unrestricted use, distribution, and reproduction in any medium, provided you give appropriate credit to the original author(s) and the source, provide a link to the Creative Commons license, and indicate if changes were made.

References

- Bertrand MM, Delmond L, Mezars R, Ripoche J, Marcri F, Prudhomme M (2014) Is low tie ligation truly reproducible in colorectal cancer surgery? Anatomical study of the inferior mesenteric artery division branches. *Surg Radiol Anat* 36:1057–1062
- Boström P, Haapamäki MM, Matthiessen P, Ljung R, Rutegård J, Rutegård M (2015) High arterial ligation and risk of anastomotic leakage in anterior resection for rectal cancer in patients with increased cardiovascular risk. *Colorectal Dis* 17:1018–1027
- Buunen M, Lange MM, Ditzel M, Kleinrensink GJ, van de Velde CJH, Lange JF (2009) Level of arterial ligation in total mesorectal excision (TME): an anatomical study. *Int J Colorectal Dis* 24:1317–1320
- Candela G, Di Libero L, Varriale S, Manetta F, Giordano M, Maschino A, Argenziano G, Pizza A, Sciascia V, Napolitano S, Sanitini L (2008) Effects of high and low ligation on survival in patients operated for colorectal cancer. *Chir Ital* 60:75–81
- Chen SC, Song XM, Chen ZH, Li MZ, He YL, Zhan WH (2010) Role of different ligation of the inferior mesenteric artery in sigmoid colon or rectal cancer surgery: a meta-analysis. *Zhonghua Wei Chang Wai Ke Za Zhi* 13:674–677
- Cirocchi R, Trastulli S, Farinella E, Desiderio J, Vettoretto N, Parisi A, Boselli C, Noya G (2012) High tie versus low tie of the inferior mesenteric artery in colorectal cancer: a RCT is needed. *Surg Oncol* 21:111–123
- Fazio VW, Fletcher J, Montague D (1980) Prospective study of the effect of resection of the rectum on male sexual function. *World J Surg* 4:149–152
- Höer J, Roegels A, Prescher A, Klosterhalfen B, Töns C, Schumpelick V (2000) Preserving autonomic nerves in rectal surgery. Results of surgical preparation on human cadavers with fixed pelvic sections. *Chirurg* 71:1222–1229
- Kanemitsu Y, Hirari T, Komori K, Koto T (2006) Survival benefit of high ligation of the inferior mesenteric artery in sigmoid colon or rectal cancer surgery. *Br J Surg* 93:609–615
- Komen NAP, Sliker J, Kort P, de Wilt JHW, de Harst E, van der Coene P, Gosselink MP, Tetteroo G, Graaf EJR, de Beek T, van Toom R, den Bockel W, van Verhoef C, Lange JF (2011) High tie versus low tie in rectal surgery: comparisons of anastomotic perfusion. *Int J Colorectal Dis* 26:1075–1078
- Lange MM, Buunen M, van de Velde CJ, Lange JF (2008) Level of arterial ligation in rectal cancer surgery: low tie preferred over high tie. A review. *Dis Colon Rectum* 51:112–1145
- Liang JT, Huang KC, Lai HS, Lee PH, Sun CT (2007) Oncologic results of laparoscopic D3 lymphadenectomy for male sigmoid and upper rectal cancer with clinically positive lymph nodes. *Ann Surg Oncol* 14:1980–1990
- Loftus EV, Silverstein MD, Sandborn WJ, Tremaine WJ, Harmsen WS, Zinsmeister AR (1998) Crohn's disease in Olmsted County, Minnesota, 1940–1993 (incidence, prevalence and survival). *Gastroenterology* 114:1161–1168
- McCowan C, Munro AJ, Donnan PT, Steele RJC (2013) Use of aspirin post-diagnosis in a cohort of patients with colorectal cancer and its association with all-cause and colorectal cancer specific mortality. *Eur J Cancer* 49:1049–1057
- Miles WE (1971) A method of performing abdomino-perineal excision for carcinoma of the rectum and of the terminal portion of the pelvic colon 1908. *CA Cancer J Clin* 21:361–364
- Moszkowicz D, Alsaid B, Bessede T, Penna C, Nordlinger B, Benoît G, Peschard F (2011) Where does pelvic nerve injury occur during rectal surgery for cancer? *Colorectal Dis* 13:1326–1334
- Moynihan B (1908) The surgical treatment of cancer of the sigmoid flexure and rectum. *Surg Gynaecol Obstet* 6:463–466
- Oliphant R, Nicholson G, Horgan P, Molloy R, McMillan D, Morrison D, In collaboration with the West of Scotland Colorectal Managed Clinical Network (2013) Contribution of surgical specialization to improved colorectal cancer survival. *Br J Surg* 100:1388–1395
- Perricone V, Finnis D, Ward AS, Heald RJ, Moran BJ (2004) Irreversible lower limb ischemia following ligation of the inferior mesenteric artery in the surgical treatment of rectal cancer. *Tech Coloproctol* 8:183–184

20. Rutegård M, Hemmingsson O, Matthiessen P, Rutegård J (2012) High tie in anterior resection confers no increased risk of anastomotic leakage. *Br J Surg* 99:127–132
21. Sabri S, Cotton LT (1971) Sexual function following aortoiliac reconstruction. *Lancet* 298:1218–1219
22. Sato K, Inomata M, Kakisako K, Shiraishi N, Adachi Y, Kitano S (2003) Surgical technique influences bowel function after low anterior resection and sigmoid colectomy. *Hepatogastroenterology* 50:1381–1284
23. Sekimoto M, Takemasa I, Mizushima T, Ikeda M, Yamamoto H, Doki Y, Mori M (2011) Laparoscopic lymph node dissection around the inferior mesenteric artery with preservation of the left colic artery. *Surg Endosc* 25:861–866
24. Titu LV, Tweedle E, Rooney PS (2008) High tie of the inferior mesenteric artery in curative surgery for left colonic and rectal cancers: a systematic review. *Dig Surg* 25:148–157
25. Tsujinaka S, Kawamura YJ, Tan KY, Mizokami K, Sasaki J, Maeda T, Kuwahara Y, Konishi F, Lefor A (2012) Proximal bowel necrosis after high ligation of the inferior mesenteric artery in colorectal surgery. *Scand J Surg* 101:21–25
26. Zhang C, Li GX, Ding ZH, Wu T, Zhong SZ (2006) Preservation of the autonomic nerve in rectal cancer surgery: anatomical factors in ligation of the inferior mesenteric artery. *Nan Fang Yi Ke Da Xue Xue Bao* 26:49–52