

University of Dundee

## Baraitser-Winter cerebrofrontofacial syndrome

Yates, T. M.; Turner, C. L. S.; Firth, H. V.; Berg, J.; Pilz, D. T.

*Published in:*  
Clinical Genetics

*DOI:*  
[10.1111/cge.12864](https://doi.org/10.1111/cge.12864)

*Publication date:*  
2017

*Document Version*  
Peer reviewed version

[Link to publication in Discovery Research Portal](#)

### *Citation for published version (APA):*

Yates, T. M., Turner, C. L. S., Firth, H. V., Berg, J., & Pilz, D. T. (2017). Baraitser-Winter cerebrofrontofacial syndrome. *Clinical Genetics*, 92(1), 3-9. <https://doi.org/10.1111/cge.12864>

### **General rights**

Copyright and moral rights for the publications made accessible in Discovery Research Portal are retained by the authors and/or other copyright owners and it is a condition of accessing publications that users recognise and abide by the legal requirements associated with these rights.

- Users may download and print one copy of any publication from Discovery Research Portal for the purpose of private study or research.
- You may not further distribute the material or use it for any profit-making activity or commercial gain.
- You may freely distribute the URL identifying the publication in the public portal.

### **Take down policy**

If you believe that this document breaches copyright please contact us providing details, and we will remove access to the work immediately and investigate your claim.

# Baraitser-Winter Cerebrofrontofacial Syndrome

Yates T.M.<sup>1</sup>, Turner C.L.S.<sup>2</sup>, Firth H.V.<sup>3</sup>, Berg J.<sup>4</sup>, Pilz D.T.<sup>5</sup> (corresponding author)<sup>5</sup>

<sup>1</sup>University of Glasgow, Glasgow, UK

<sup>2</sup>Peninsula Clinical Genetics Service, Royal Devon and Exeter Hospital, Exeter, Devon, UK

<sup>3</sup>Box 134 Addenbrooke's Hospital, Cambridge University Hospitals, Cambridge, UK

<sup>4</sup>Department of Clinical Genetics, Ninewells Hospital, Dundee, UK

<sup>5</sup>West of Scotland Genetics Service, Queen Elizabeth University Hospital, Glasgow, UK

## Corresponding author:

Prof D.T. Pilz

West of Scotland Genetics Service, Queen Elizabeth University Hospital, Glasgow, UK, G51 4TF

Email: Daniela.Pilz@ggc.scot.nhs.uk

Tel . 0044 141 354 9200

Fax. 0044 141 232 7986

This is the peer reviewed version of the following article: 'Baraitser-Winter Cerebrofrontofacial Syndrome', Clinical Genetics, which has been published in final form at <http://dx.doi.org/10.1111/cge.12864>. This article may be used for non-commercial purposes in accordance with Wiley Terms and Conditions for Self-Archiving

**Conflict of interest**

The authors declare no competing interests.

**Acknowledgments**

We would like to thank the patients and families for permission to use their pictures in this review. We would also like to thank Mr Hood Mugalaasi, Genetics Laboratory Cardiff, UK, for providing laboratory support.

**Keywords:** *ACTB*, *ACTG1*, Baraitser-Winter Cerebrofrontofacial Syndrome, Baraitser-Winter Syndrome, Coloboma, Pachygyria.

## Abstract

Baraitser-Winter Cerebrofrontofacial syndrome (BWCFF) [BRWS; MIM #243310, 614583] is a rare developmental disorder affecting multiple organ systems. It is characterised by intellectual disability (mild to severe) and distinctive facial appearance (metopic ridging/trigonocephaly, bilateral ptosis, hypertelorism). The additional presence of cortical malformations (pachygyria/lissencephaly) and ocular colobomata are also suggestive of this syndrome. Other features include moderate short stature, contractures, congenital cardiac disease and genitourinary malformations. BWCFF is caused by missense mutations in the cytoplasmic beta- and gamma-actin genes *ACTB* and *ACTG1*. We provide an overview of the clinical characteristics (including some novel findings in four recently diagnosed patients), diagnosis, management, mutation spectrum and genetic counselling.

## Introduction

The Baraitser-Winter syndrome [BRWS; MIM #243310, 614583] was first described in 1988<sup>1</sup>. It is a rare, autosomal dominant, developmental disorder. The main features include a distinctive facial appearance (metopic ridging/trigonocephaly, bilateral ptosis, hypertelorism), intellectual disability and structural brain abnormalities, predominantly pachygyria. Causative missense mutations in the *ACTB* [MIM 102630] and *ACTG1* [MIM 102560] genes were identified in 2012<sup>2</sup>. Two other disorders, Fryns-Aftimos syndrome [MIM #243310]<sup>3</sup> and Cerebrofrontofacial syndromes types 1 and 3 [MIM #243310]<sup>4</sup> were previously thought to be separate clinical entities. It has now been demonstrated that they are also caused by *ACTB* & *ACTG1* mutations, and Baraitser-Winter Cerebrofrontofacial syndrome (BWCFF) has been put forward as a unifying name<sup>5</sup>. More recently, fetal cases with microlissencephaly have been described, further extending the phenotypic spectrum<sup>6</sup>. Here we report the first instance of parent-child transmission, review the phenotypic and molecular characteristics of the approximately sixty cases published to date, illustrating key points with two additional patients. We discuss diagnosis, management, mutation spectrum and genetic counselling.

## Clinical overview

### Craniofacial characteristics

Individuals with BWCFF have a characteristic craniofacial appearance (Table 1), but there is a wide spectrum in severity. Hypertelorism, which may be significant<sup>7</sup>, and congenital non-myopathic ptosis is present in almost all cases. The eyebrows are often arched, which can increase with age. This may be partly due to an effort to raise the eyelids, although it is also seen in the absence of ptosis. The palpebral fissures are usually long and may be downslanting<sup>7-8</sup>. Epicanthic folds can be present<sup>1,9</sup>. Partial absence of the upper eyelashes has been reported<sup>8,10</sup>.

Trigonocephaly or metopic ridging, associated with premature closure of the metopic suture, is common. A recently diagnosed female with a novel mutation had sagittal craniosynostosis, not previously reported, which required surgical correction (Fig. 1a, Patient 2). There is a round, flattened appearance to the face in infants. A progressive coarsening of facial features develops with age. The nose is usually short with a broad nasal bridge, anteverted nares and depressed nasal tip. A long philtrum, thin vermillion border and macrostomia are common<sup>5</sup>. Micro- or retrognathia may be present<sup>6,10</sup>. The palate is usually high arched. Cleft lip and palate are seen in some patients. The ears are often posteriorly rotated, small and dysplastic<sup>5</sup>.

## Ocular features

Uni – or bilateral colobomata are present in about one third of patients, affecting the iris or retina<sup>2,5-6</sup>. Eyelid colobomata have been reported<sup>8</sup>. Microphthalmia is seen, but is uncommon<sup>5,9</sup>. There have been some reports of cataracts, myopia and strabismus<sup>8,11-12</sup>. A recently diagnosed male with a novel mutation presented with a unilateral congenital glaucoma, not previously reported in BWCFF (Fig. 1b, Patient 4).

## Hearing

Hearing loss is present in some cases, usually sensorineural, and can be progressive<sup>2,11,13</sup>.

## Growth and musculoskeletal manifestations

Mild to moderate short stature in adulthood is common<sup>2,5</sup>. The neck is often short and may be webbed. Pterygia may affect one or more of the axillae, elbows and popliteal regions<sup>7-8</sup>. Pectus deformities are common and the nipples are often wide

spaced, hypoplastic and may be inverted. The shoulder muscle bulk may be reduced to a variable extent. Many patients develop an unusual posture with anteverted shoulders, flexed elbows and knees<sup>5</sup>. Camptodactyly and clinodactyly are rarer features<sup>3,10-11</sup>. The hallux may be broad and, uncommonly, duplex<sup>5,7</sup>. Talipes equinovarus is seen infrequently<sup>5</sup>.

## Neurology

Cortical brain malformations have been reported in 60-70% of patients, and are most consistently seen in those with an *ACTG1* mutation<sup>5</sup>. Pachygyria, frontal or perisylvian, is most common (Fig. 2)<sup>5-6</sup> (personal observation). Lissencephaly with diffuse agyria has also been reported<sup>6,9</sup>. A few have periventricular nodules. The corpus callosum often appears short and thick or may be hypoplastic or absent. Prominent perivascular spaces are common (Fig. 2a & b). Infratentorial structures are usually normal<sup>5</sup>. However, recently a fetus with an *ACTG1* mutation, microlissencephaly and underdeveloped brain stem and cerebellum has been reported<sup>6</sup>.

Microcephaly can be a feature. This is mostly mild with postnatal onset. However, Poirier et al<sup>6</sup> reported two fetal cases with *ACTG1* mutations and severe microcephaly, associated with lissencephaly/agyria. They described a third patient



with features of BWCFF, who presented with microcephaly and perisylvian pachygyria, who also had an *ACTG1* mutation. The case of diffuse agyria previously described by Ramer et al<sup>9</sup> with an *ACTB* mutation<sup>2</sup>, also had significant microcephaly.

Developmental delay and learning difficulties are present in the vast majority of patients. Mild to moderate developmental delay may be found to a variable extent in those with no structural brain anomalies. Pachygyria and other structural cerebral changes are associated with mild to profound intellectual disability (ID), usually in keeping with the severity of the cortical malformation<sup>2,5,7</sup>.

Epilepsy has so far only been seen in association with a structural brain anomaly and age of onset is very variable. The seizure disorder may be refractory to treatment. Other neurological features include generalised hypotonia or spasticity of the lower limbs<sup>2,5,7</sup>.

Gearing et al.<sup>14</sup> reported monozygotic twins with severe, progressive dystonia from the age of twelve years, with a unique p.Arg183Trp *ACTB* mutation. This has not been found in any other cases, and it remains to be seen whether this is a feature specific to this family.

## Cardiovascular

Congenital cardiac disease is a feature in around one third of patients. A patent ductus arteriosus is the most frequent finding. Ventricular or atrial septal defects have been reported<sup>7,10,13</sup> and rarely bicuspid aortic valve and aortic stenosis<sup>9</sup>, mitral valve regurgitation<sup>5</sup> and tricuspid regurgitation<sup>10</sup>.

## Genitourinary

Genitourinary tract abnormalities include hydronephrosis, which is mostly bilateral<sup>5,10</sup>. Ectopic kidneys may also be a feature<sup>5</sup>. Renal duplication is found more rarely<sup>10,13</sup>. Undescended testes have been reported<sup>9,13</sup>.

## Gastrointestinal

Umbilical hernias are relatively common, inguinal hernias less so<sup>8,13</sup>. Achalasia and bulbar palsy requiring gastrostomies were present in the twins reported by Gearing et al<sup>14</sup>. However as previously noted, these features may be unique to this family.

## Antenatal

Pregnancy is usually uneventful with normal growth. Two cases had hydrops fetalis with marked polyhydramnios<sup>7</sup>. Of note, these patients also had a more severe craniofacial phenotype.

## Malignancy

Only two previously reported BWCFF patients have presented with haematological malignancies<sup>2,5</sup>. One of them, with an *ACTB* mutation, developed a precursor B-cell acute lymphatic leukaemia (ALL) at the age of eight years. The other, with an *ACTG1* mutation, developed a cutaneous lymphoma at the age of nineteen years.

## Mutation spectrum & genotype-phenotype correlation

Baraitser-Winter Cerebrofrontofacial syndrome is caused by heterozygous missense mutations in *ACTB* (Chr 7p22.1) and *ACTG1* (Chr 17q25.3), which demonstrate clustering (Fig. 3) suggesting gain-of-function, but a dominant negative effect is also a possible mechanism<sup>2,15</sup>. This is supported by the observation that no similar phenotype has been found with deletions or duplications of these genes<sup>2</sup>. *ACTB* mutations predominate so far. It is notable that amino acid 196 is most often affected,

with sixteen recurrent cases thus far (p.Arg196His, p.Arg196Cys)<sup>5</sup>, (and unpublished data). There is clinical heterogeneity amongst this group, even in those with the same mutation, suggesting the involvement of modifier genes<sup>5</sup>.

*ACTB* and *ACTG1* have a highly similar structure<sup>16</sup>, and it could therefore be surmised that mutations in either would have similar phenotypic effects. However, a single case with an *ACTG1* mutation (p.Thr120Ile) demonstrated a milder craniofacial phenotype than several with an analogous *ACTB* variant<sup>2,7</sup>. Therefore, it has been suggested that *ACTB* mutations result in a more severe phenotype<sup>2,7</sup>. Our observations indicate that a severe craniofacial phenotype has so far been associated with *ACTB* variants, whereas *ACTG1* mutation carriers are more likely, although not consistently<sup>17</sup>, to have a cortical brain malformation, hence also more severe intellectual disability and/or epilepsy. Indeed, the two fetuses described by Poirier et al.<sup>6</sup> with microlissencephaly and facial features of BWCFF had novel mutations in *ACTG1* (p.Ile75Leu & p.Pro343Ile). However, it should be noted that parental studies could not be undertaken in these cases, and therefore it could not be proven that the mutations were *de novo*. An analogous *ACTB* p.Ile75Thr mutation has been described<sup>5</sup>. Unfortunately, the patient was lost to follow-up, but was not thought to have comparable severe cerebral anomalies. In the same publication Poirier et al also reported a nine year old male with BWCFF and an *ACTG1* mutation (p.Met153Ile), who had pachygyria. It should be noted that a case of agyria has also been documented with an *ACTB* mutation (p.Leu65Val)<sup>2,9</sup>.

Overall, it appears that *ACTB* mutations can be associated with a more severe craniofacial phenotype, whereas those in *ACTG1* are more likely to result in significant brain structural abnormalities. However, given the small number of cases involved, it is not yet possible to definitively determine the differences in phenotype based on the gene affected. The phenotypic spectrum is likely to broaden with an increasing number of affected individuals being identified.

### Genetic and molecular basis

Actin has six different protein isoforms:  $\alpha_{\text{skeletal-actin}}$ ,  $\alpha_{\text{cardiac-actin}}$ ,  $\alpha_{\text{smooth-actin}}$ , and  $\gamma_{\text{smooth-actin}}$  are expressed only in muscle cells. The cytoplasmic actin genes, *ACTB* ( $\beta_{\text{cyto-actin}}$ ) and *ACTG1* ( $\gamma_{\text{cyto-actin}}$ ), however, are ubiquitously expressed in vertebrates. These two isoforms share an almost identical structure, differing by only four amino acids<sup>16</sup>. Actins polymerise in vivo (F-actins), and these polymers play a number of crucial roles in the cellular cytoskeleton, for example maintenance of cell shape and mediation of cell-cell signalling. The ability of actin to rapidly polymerise and depolymerise allows for an adaptable and constantly changing cytoskeletal structure to regulate the intracellular environment and interactions with other cells<sup>18</sup>. There is some redundancy between cyto-actin isoforms, which may be expected, given the similarity of protein sequence, and they can easily co-polymerise<sup>19</sup>. For

example, *Actg1*-null mice fibroblasts show no reduction in overall actin levels due to increased levels of other isoforms, including  $\beta_{\text{cyto}}$ -actin<sup>20</sup>.

However,  $\beta_{\text{cyto}}$ -actin and  $\gamma_{\text{cyto}}$ -actin have differential intracellular localisation patterns<sup>21</sup>, as well as being highly conserved across mammal and bird species, suggesting non-redundant roles. *Actb*-null mice do not survive to birth<sup>22</sup>. Loss of *Actb* exclusively in neurons results in abnormal cortical folding in the cerebellum and hippocampus, as well as partial agenesis of the corpus callosum<sup>23</sup>. Expression of *Actb* can also vary in a tissue-specific manner, i.e. miRNA-mediated regulation of translation via an alternative transcript affecting the 3' UTR increases expression in neuronal cells<sup>24</sup>. In addition, post-translational modification by arginylation of  $\beta_{\text{cyto}}$ -actin aids cellular movement and increases actin polymerisation<sup>26</sup>.

*Actg1*-null mice, in contrast, are viable, albeit with reduced survival in the immediate post-natal period<sup>26</sup>. Specific knockout of *Actg1* in skeletal muscle results in progressive myopathy and muscle cell death in mice<sup>27</sup>. *Actg1* regulation also differs: arginylated  $\gamma_{\text{cyto}}$ -actin is marked for ubiquitin-mediated degradation<sup>28</sup>. Adjustment of *Actg1* levels can additionally be achieved by nonsense-mediated decay through production of an alternative transcript including a premature termination codon<sup>29</sup>.

There is some evidence of tissue-specific cyto-actin functions, with relevance to the pathogenesis of BWCFF. Actin polymers play an important role in brain development. The actin cytoskeleton contributes to axonal growth via myosin interactions. It also acts as a guidance mechanism for the developing axon mediated by actin-binding proteins responding to chemical cues in the external environment<sup>30</sup>. As well as cytoplasmic functions, actin can regulate gene expression in neurons, controlling neurite outgrowth<sup>31</sup>. This appears to be mediated through the serum response factor (SRF) pathway.

In auditory development, cyto-actin is required for stereocilia hair cell development in the ear in mice, but only one isoform needs to be present. However, loss of either *Actb* or *Actg1* results in distinct types of progressive hearing loss over time<sup>32</sup>. Of note, familial sensorineural hearing loss with no other systemic features has been associated with mutations in *ACTG1* (DFNA 20/26- MIM #604717). These are missense mutations, but are non-overlapping with those found in BWCFF<sup>33-34</sup>.

Recurrent somatic mutations in *ACTB* have been found in large B-cell lymphoma<sup>35</sup>, and a somatic mutation has been shown in a gastric adenocarcinoma<sup>36</sup>.  $\gamma_{\text{cyto}}$ -actin is upregulated in sporadic lung and colon carcinomas, with an associated increase in invasiveness of the cancer cells<sup>37</sup>. Actin polymers (F-actin) can increase the transcriptional activity of the transcriptional co-activator  $\beta$ -catenin, known to be dysregulated in many cancers<sup>38</sup>.

## Diagnosis and counselling

A diagnosis of Baraitser-Winter syndrome should be considered in patients presenting with characteristic dysmorphism (metopic ridging/trigonocephaly, arched eyebrows, hypertelorism, congenital ptosis, short nose) together with intellectual disability of varying severity. Other suggestive findings include ocular coloboma and pachygyria. The age of presentation needs to be taken into account, as facial appearance changes significantly over time.

Differential diagnoses may include Noonan syndrome [MIM # 163950], which shares some facial similarities, as well as pectus abnormalities and neck webbing.

Coloboma is very rare in Noonan syndrome and it is not normally associated with cortical brain malformations. The long palpebral fissures may be reminiscent of Kabuki syndrome [MIM #147920; MIM #300867]. Similarities may be found with other syndromes associated with hypertelorism (Teebi hypertelorism syndrome [MIM #145420], Aarskog syndrome [MIM #305400]) and at the extreme end, conditions with frontonasal dysplasia. Ptosis and pterygia overlap with features seen in Escobar syndrome [MIM #265000].



Molecular diagnosis is made by sequencing of the *ACTB* and/or *ACTG1* genes. This may be a single gene approach, or as part of NGS based targeted or whole exome sequencing. Mutations are usually *de novo*, however, in this review we report for the first time a parent with BWCFF and an affected child (Fig 1a, Patient 1, and 2a and 2b; detailed clinical data will be presented elsewhere).

Several patients with a presentation suggestive for BWCFF syndrome with no *ACTB/ACTG1* variants have been identified<sup>5</sup>, therefore there may be further molecular heterogeneity.

As BWCFF is usually associated with *de novo* mutations, the recurrence risk for siblings is low. Prenatal testing can be offered for known variants.

### **Investigations, management and surveillance**

Suggested investigations in a patient with probable or definite BWCFF should include: formal ophthalmological examination, audiometry, echocardiogram, and renal ultrasound scanning. Brain MRI should be considered in the presence of moderate to severe intellectual disability and/or seizure disorder. In patients with mild intellectual disability and without epilepsy, cerebral neuroimaging can be considered on a case by case basis. In cases of significant trigonocephaly,

hypertelorism, or premature fusion of other cranial sutures, referral to a craniofacial surgery department is indicated.

Surveillance of psychomotor development and cognitive function will be required in all patients. The possible occurrence of a hearing impairment and its progression will need to be monitored. Some patients will need surgical correction of their ptosis, and those with coloboma or microphthalmia will need screening for glaucoma as this can be a long term complication<sup>39</sup>. Treatment may be required for congenital cardiac disease, renal tract malformations and epilepsy. Cleft lip and palate will require surgical repair.

So far, the occurrence of malignancy in BWCFF appears to be rare, and it is yet to be determined whether this condition is associated with a predisposition to cancer. Therefore, screening is currently not recommended.

## **Conclusion**

BWCFF is becoming a defined clinical entity, however with a wider spectrum of severity than previously thought, with milder and more severe phenotypes having being identified. Typical craniofacial features are crucial in diagnosis, whereas pachygyria/lissencephaly and colobomata are important, but not consistent, clues (Table 1). There are also a number of features unique to individual patients, and it

remains to be determined whether these form part of the syndrome. Future challenges lie in understanding the functional consequences of the underlying actin mutations and the resulting phenotype. Given the ubiquitous expression of cytoplasmic actins, this will be a complex task.

## References

1. Baraitser M, Winter RM. Iris coloboma, ptosis, hypertelorism, and mental retardation: a new syndrome. *J Med Genet* 1988; 25: 41-43.
2. Rivière J-B, van Bon BWM, Hoischen A et al. *De novo* mutations in the actin genes *ACTB* and *ACTG1* cause Baraitser-Winter syndrome. *Nat Genet* 2012; 44 (4): 440-444.
3. Fryns J-P, Aftimos S. New MR/MCA syndrome with distinct facial appearance and general habitus, broad and webbed neck, hypoplastic inverted nipples, epilepsy and pachygyria of the frontal lobes. *J Med Genet* 2000; 37: 460-462.
4. Winter RM. Editorial comment – Cerebro-fronto-facial syndrome: three types? *Clin Dysmorphol* 2001; 10: 79-80.
5. Verloes A, Di Donato N, Masliah-Planchon J et al. Baraitser-Winter cerebrofrontofacial syndrome: delineation of the spectrum in 42 cases. *Eur J Hum Genet* 2015; 23: 292-301.

6. Poirier K, Martinovic J, Laquerrière A et al. Rare *ACTG1* variants in fetal microlissencephaly. *Eur J Med Genet* 2015; 58: 416-418.
7. Di Donato N, Rump A, Koenig R et al. Severe forms of Baraitser-Winter syndrome are caused by *ACTB* mutations rather than *ACTG1* mutations. *Eur J Hum Genet* 2014; 22: 179-183.
8. Guion-Almeida ML, Richieri-Costa A. Frontonasal dysplasia, macroblepharon, eyelid colobomas, ear anomalies, macrostomia, mental retardation and CNS structural anomalies: defining the phenotype. *Clin Dysmorphol* 2001; 10: 81-86.
9. Ramer JC, Lin AE, Dobyns WB et al. Previously apparently undescribed syndrome: shallow orbits, ptosis, coloboma, trigonocephaly, gyral malformations, and mental and growth retardation. *Am J Med Genet* 1995; 57: 403-409.
10. Koçak Eker H, Betül BE, Ünal S, Masliah-Planchon J, Drunat S, Verloes A. Cerebro-fronto-facial syndrome type 3 with polymicrogyria: A clinical presentation of Baraitser-Winter syndrome. *Eur J Med Genet* 2014; 57: 32-36.
11. Johnston JJ, Wen K-K, Keppler-Noreuil K et al. Functional Analysis of a De Novo *ACTB* Mutation in a Patient with Atypical Baraitser-Winter Syndrome. *Hum Mutat* 2013; 34 (9): 1242-1249.
12. Rossi M, Guerrini R, Dobyns WB, Andria G, Winter RM. Characterization of brain malformations in the Baraitser-Winter Syndrome and review of the literature. *Neuropediatrics* 2003; 34: 287-292.

13. Der Kaloustian VM, Pelletier M, Costa T, Blackston DR, Oudjhane K. A new syndrome with craniofacial and skeletal dysmorphisms and developmental delay. *Clin Dysmorphol* 2001; 10: 87-93.
14. Gearing M, Juncos JL, Procaccio V et al. Aggregation of actin and cofilin in identical Twins with juvenile-onset dystonia. *Ann Neurol* 2002; 52: 465-476.
15. Hundt N, Preller M, Swolski O et al. Molecular mechanisms of disease-related human  $\beta$ -actin mutations p.R183W and p.E364K. *FEBS J* 2014; 281 (23):5279-5291.
16. Perrin BJ, Ervasti JM. The actin gene family: function follows isoform. *Cytoskeleton* 2010; 67: 630-634.
17. Di Donato N, Kuechler A, Velgano S et al. Update on the *ACTG1*-Associated Baraitser-Winter Cerebrofrontofacial Syndrome. *Am J Med Genet Part A* 2016; 9999A: 1-8.
18. Fletcher DA, Mullins RD. Cell mechanics and the cytoskeleton. *Nature* 2010; 463 (7280): 485-492.
19. Bergeron SE, Zhu M, Thiem SM, Friderici KH, Rubenstein PA. Ion-dependent Polymerization Differences between Mammalian  $\beta$ - and  $\gamma$ -Nonmuscle Actin Isoforms. *J Biol Chem* 2010; 285 (21): 16087-16095.
20. Bunnell TM, Ervasti JM. Delayed embryonic development and impaired cell growth and survival in *Actg1* null mice. *Cytoskeleton (Hoboken)* 2010; 67 (9): 564-572.

21. Dugina V, Zwaenepoel I, Gabbiani G, Clément S, Chaponnier C.  $\beta$ - and  $\gamma$ -cytoplasmic actins display distinct distribution and functional diversity. *J Cell Sci* 2009; 122: 2980-2988.
22. Bunnell TM, Burbach BJ, Shimizu Y, Ervasti JM.  $\beta$ -Actin specifically controls cell growth, migration and the G-actin pool. *Mol Biol Cell* 2011; 22(21): 4047-4-58.
23. Cheever TR, Li B, Ervasti JM. Restricted Morphological and Behavioral Abnormalities following Ablation of  $\beta$ -Actin in the Brain. *PLoS One* 2012; 7(3): e32970.
24. Ghosh T, Soni K, Scaria V, Halimani M, Bhattacharjee C, Pillai B. MicroRNA-mediation up-regulation of an alternatively polyadenylated variant of the mouse cytoplasmic  $\beta$ -actin gene. *Nucleic Acids Res* 2008; 36 (19): 6318-6332.
25. Karakozova M, Kozak M, Wong CCL et al. Arginylation of  $\beta$ -actin regulates actin cytoskeleton and cell motility. *Science* 2006; 313 (5784): 192-196.
26. Belyantseva IA, Perrin BJ, Sonnemann KJ et al.  $\gamma$ -Actin is required for cytoskeletal maintenance but not development. *Proc Natl Acad Sci* 2009; 106 (24): 9702-9708.
27. Sonnemann KJ, Fitzsimons DP, Patel JR et al. Cytoplasmic  $\gamma$ -actin is not required for skeletal muscle development but its absence leads to a progressive myopathy. *Dev Cell* 2006; 11: 387-397.
28. Zhang F, Saha S, Shabalina S, Kashina A. Differential arginylation of actin isoforms is regulated by coding-sequence-dependent degradation. *Science* 2010; 329 (5998): 1534-1537.

29. Drummond MC, Friderici KH. A novel actin mRNA splice variant regulates *ACTG1* expression. PLoS Genet 2013; 9(10): e1003743.
30. Gomez TM, Letourneau PC. Actin dynamics in growth cone motility and navigation. J Neurochem 2014; 129 (2): 221-234.
31. Stern S, Debre E, Stritt C, Berger J, Posern G, Knöll B. A nuclear actin function regulates neuronal motility by serum response factor-dependent gene transcription. J Neurosci 2009; 29 (14): 4512-4518.
32. Perrin BJ, Sonnemann KJ, Ervasti JM.  $\beta$ -actin and  $\gamma$ -actin are each dispensible for auditory hair cell development but required for stereocilia maintenance. PLoS Genet 2010; 6(10): e1001158.
33. Rendtorff ND, Zhu M, Fagerheim T et al. A novel missense mutation in *ACTG1* causes dominant deafness in a Norwegian DFNA20/26 family, but *ACTG1* mutations are not frequent among families with hereditary hearing impairment. Eur J Hum Genet 2006; 14: 1097-1105.
34. van Wijk E, Krieger E, Kemperman MH et al. A mutation in the gamma actin 1 (*ACTG1*) gene causes autosomal dominant hearing loss (DFNA20/26). J Med Genet 2003; 40: 879-884.
35. Lohr JG, Stojanov P, Lawrence MS et al. Discovery and prioritization of somatic mutations in diffuse large B-cell lymphoma (DLBCL) by whole-exome sequencing. Proc Natl Acad Sci 2016; 145 (4): 389-99.
36. Forbes SA, Beare D, Gunasekaran P et al. COSMIC: exploring the world's knowledge of somatic mutations in human cancer. Nucleic Acids Res 2015; 43: D805-811.

37. Dugina V, Khromova N, Rybko V et al. Tumor promotion by  $\gamma$  and suppression by  $\beta$  non-muscle actin isoforms. *Oncotarget* 2015; 6 (16): 14556-14571.
38. Yamazaki S, Yamamoto K, de Lanerolle P, Harata M. Nuclear F-actin enhances the transcriptional activity of  $\beta$ -catenin by increasing its nuclear localization and binding to chromatin. *Histochem Cell Biol* 2016; 145 (4): 389-99.
39. Skalicky SE, White AJR, Grigg JR et al. Microphthalmia, anophthalmia and coloboma and associated ocular and systemic features. *JAMA Ophthalmol* 2013; 131 (12): 1517-1524.
40. Retterer K, Juusola J, Cho MT et al. Clinical application of whole-exome sequencing across clinical indications. *Genet Med* 2016; 18(7): 696-704.



**Figure 1a.** BWCFF mother (2a&b; ages 3.5y and 31y)-daughter (1; age 6.75y) pair. Features common to both include arched eyebrows, bilateral colobomata, short nose with broad root, long philtrum and thin upper lip. Patient 1 has metopic ridging. Patient 2 had sagittal craniosynostosis, which has not been previously reported. Note coarsening of facial features with age in patient 2. The familial novel *ACTB* mutation is shown.

**Figure 1b.** Three further BWCFF patients. Note typical facial appearance including arched eyebrows, ptosis (patients 3 & 5), hypertelorism, short nose, long philtrum and thin upper lip. Patient 4 (8y) has **left sided** unilateral, congenital glaucoma, not previously reported in BWCFF. Each patient's mutation is shown. The **mutation** in patient 3 (8y) has been identified in one other patient<sup>40</sup>. Patient 4 has a novel mutation. The **mutation** in patient 5 (13y) is the most common in BWCFF (this patient was previously published<sup>5</sup>).

**Figure 2.** Neuroimaging features: A & B axial T2 weighted images, C axial and D sagittal T1 weighted images. Frontal pachygyria shown in A & B (black arrows) and more widespread pachygyria (black arrows) in C. Short thick corpus callosum shown in D. **Prominent perivascular spaces are shown in A & B.**

**Figure 3.** Recurrent mutations in BWCFF. *ACTB* (Refseq accession NM\_001101.3) and *ACTG1* (Refseq accession NM\_001199954.1) genes are combined due to almost identical exon structure. Light grey: coding exons; dark grey: non coding exons. The first amino acid of each exon is shown. Functional domains: Divalent cation (Mg<sup>2+</sup>/Ca<sup>2+</sup>) binding domains (black arrows); Adenosine nucleotide binding domains (white arrows) and DNase binding loop (triangles). Mutations with two or more documented cases are shown.

#### Figure legends

**Table 1. Clinical features of BWCFF.** Characteristics are divided according to frequency. Cardinal features of BWCFF highlighted in bold. Features with less than 10% occurrence in published literature not included.

\*Pachygyria/lissencephaly (60-70% of patients) and colobomata (25-30%) are major clues to the diagnosis of BWCFF.



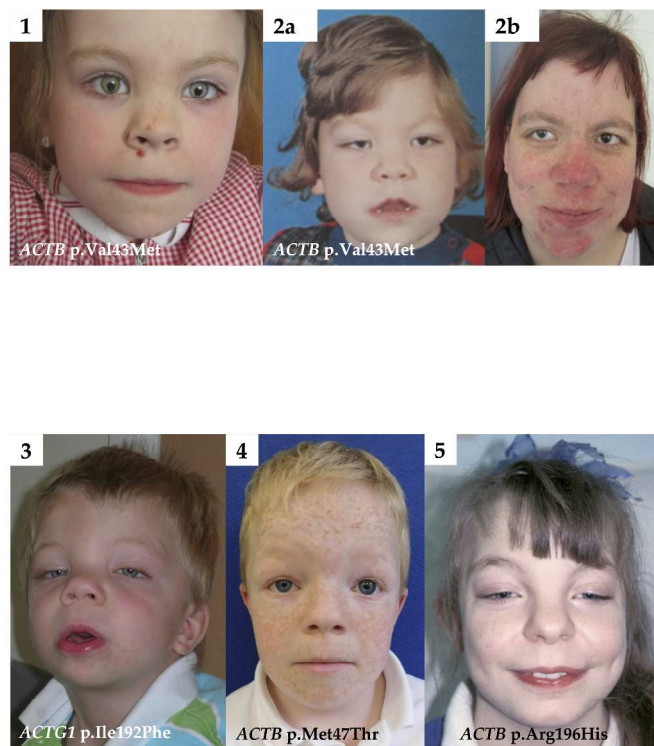

Figure 1 - legend as per manuscript text

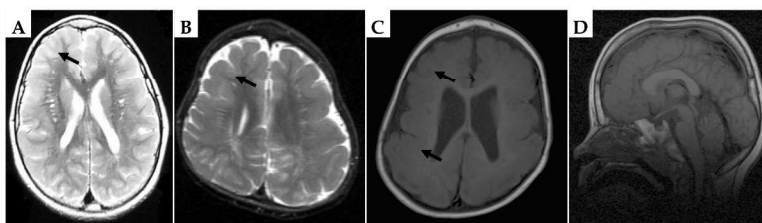

Figure 2 - legend as per manuscript text

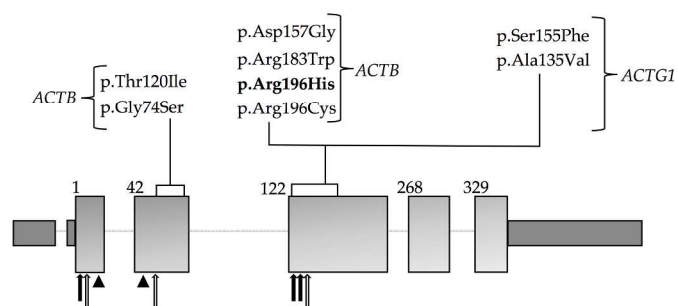

Figure 3 - legend as per manuscript text

**Cardinal Features**

- Intellectual disability (mild/moderate/severe)
- Trigonocephaly/metopic ridging
- Hypertelorism
- Ptosis
- Arched eyebrows

**Features present in >50%**

- Pachygyria / lissencephaly\*
- Epilepsy
- Long palpebral fissures
- Short nose, anteverted nares, wide nasal tip, long philtrum
- Thin upper lip, macrostomia, prominent lower lip
- Dysplastic ears
- Short, webbed neck, pectus

**Features present in <50%**

- Coloboma\*
- Microphthalmia
- Deafness
- Agenesis/thickened corpus callosum
- Cleft lip/palate
- Kyphosis/scoliosis
- Reduced knee/elbow extension

Table 1 - legend as per manuscript text