

University of Dundee

**International consensus guideline for reporting transmission electron microscopy results in the diagnosis of Primary Ciliary Dyskinesia (BEAT PCD TEM Criteria)**

Shoemark, Amelia; Boon, Mieke; Brochhausen, Christoph; Bukowy-Bieryllo, Zuzanna; Margherita De Santi, Maria; Goggin, Patricia

*Published in:*  
European Respiratory Journal

*DOI:*  
[10.1183/13993003.00725-2019](https://doi.org/10.1183/13993003.00725-2019)

*Publication date:*  
2020

*Document Version*  
Peer reviewed version

[Link to publication in Discovery Research Portal](#)

*Citation for published version (APA):*

Shoemark, A., Boon, M., Brochhausen, C., Bukowy-Bieryllo, Z., Margherita De Santi, M., Goggin, P., Griffin, P., Hegele, R. G., Hirst, R. A., Leigh, M. W., Lupton, A., MacKenney, K., Omran, H., Pache, J-C., Pinto, A., Reinholt, F. P., Schroeder, J., Yiallourous, P., & Escudier, E. (2020). International consensus guideline for reporting transmission electron microscopy results in the diagnosis of Primary Ciliary Dyskinesia (BEAT PCD TEM Criteria). *European Respiratory Journal*, 55, [1900725]. <https://doi.org/10.1183/13993003.00725-2019>

**General rights**

Copyright and moral rights for the publications made accessible in Discovery Research Portal are retained by the authors and/or other copyright owners and it is a condition of accessing publications that users recognise and abide by the legal requirements associated with these rights.

- Users may download and print one copy of any publication from Discovery Research Portal for the purpose of private study or research.
- You may not further distribute the material or use it for any profit-making activity or commercial gain.
- You may freely distribute the URL identifying the publication in the public portal.

**Take down policy**

If you believe that this document breaches copyright please contact us providing details, and we will remove access to the work immediately and investigate your claim.

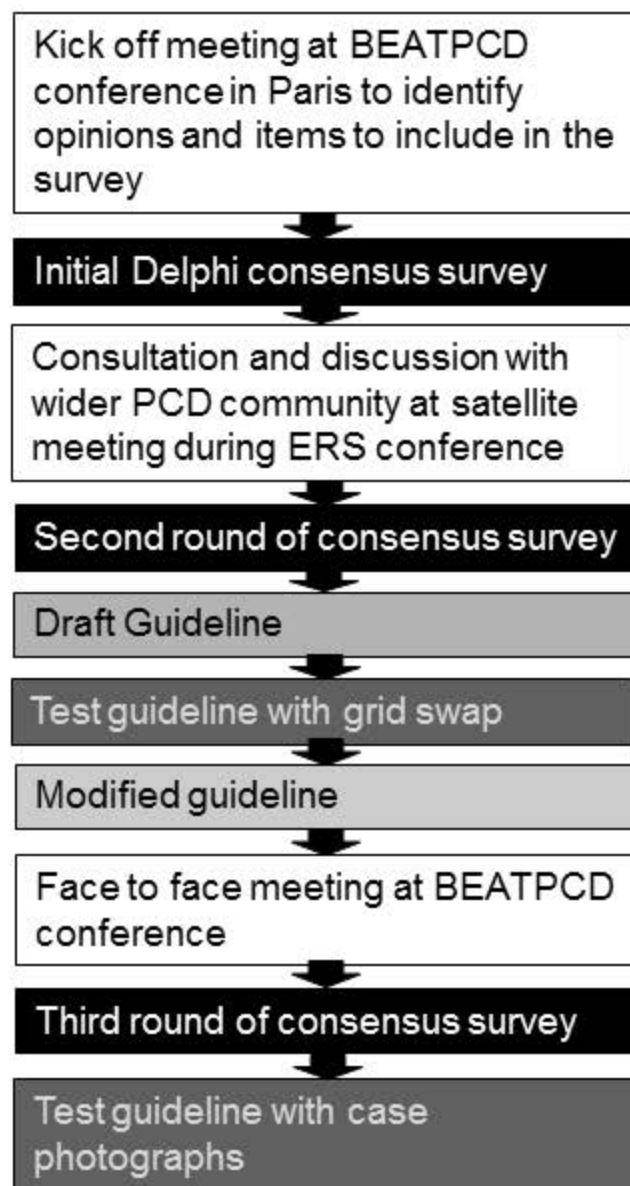

Figure1: Guideline development methodology

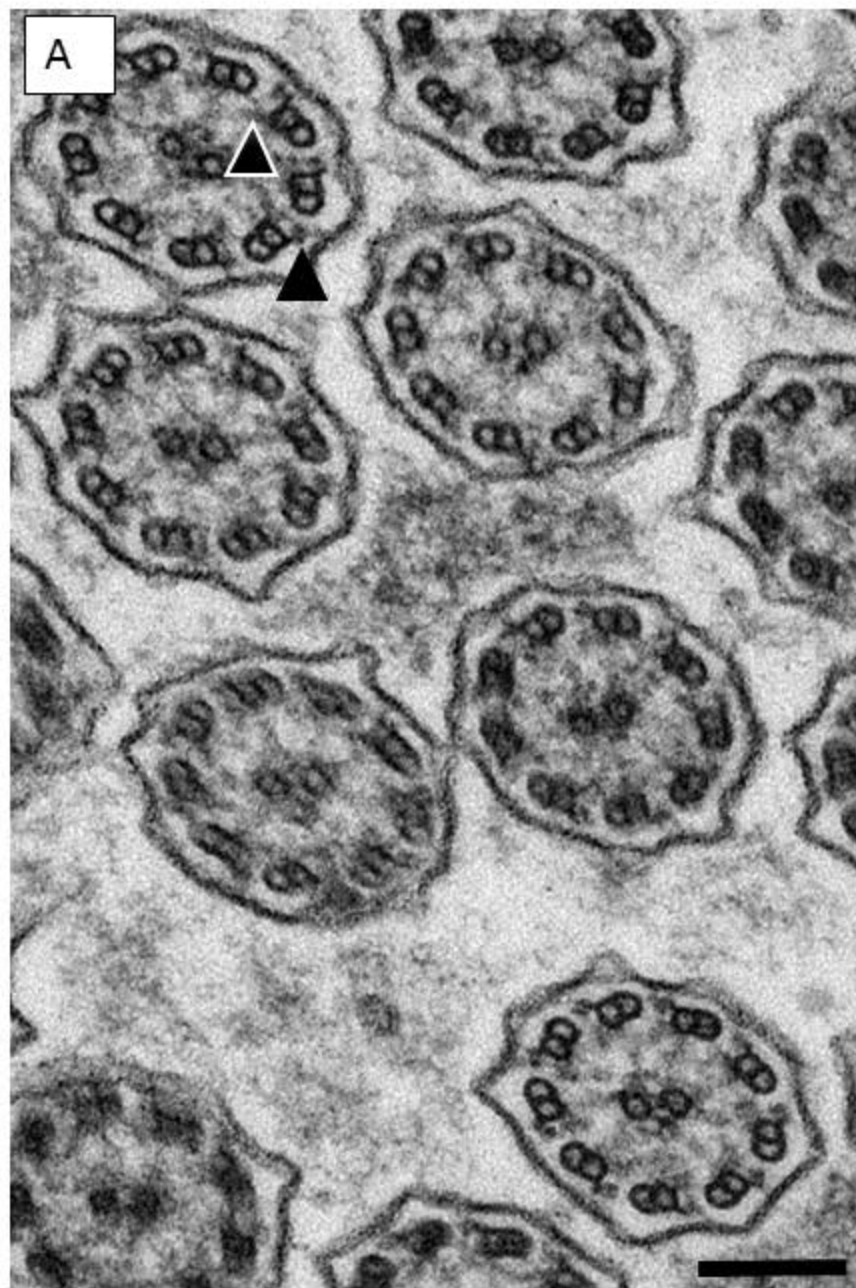

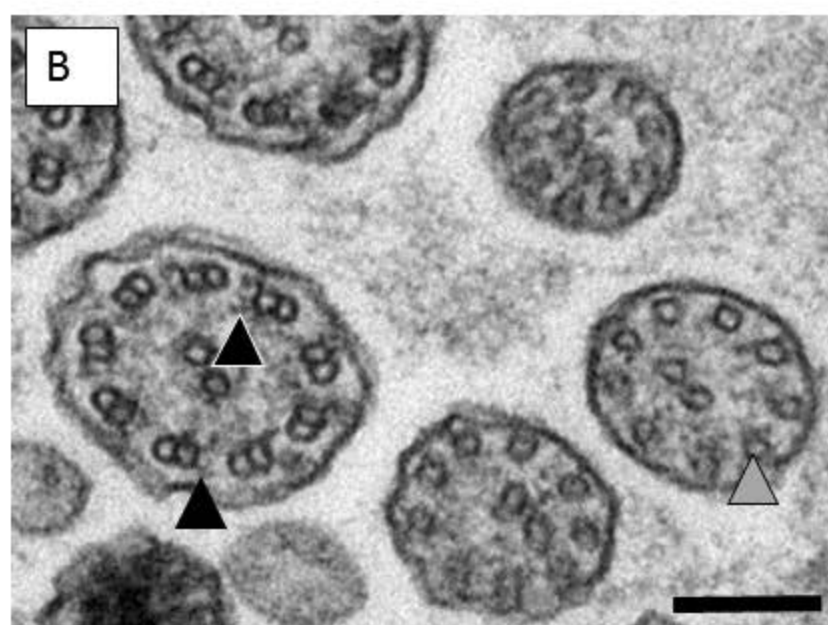

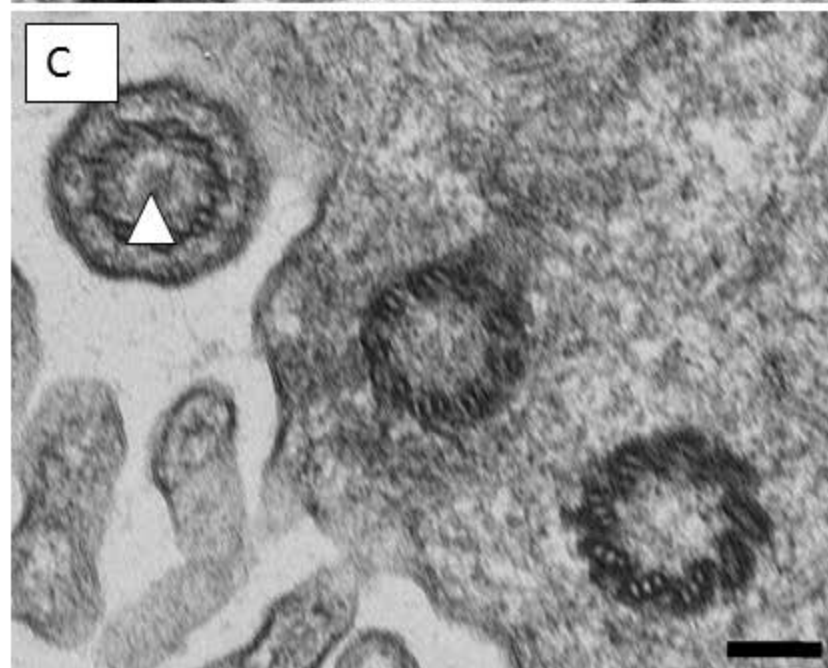

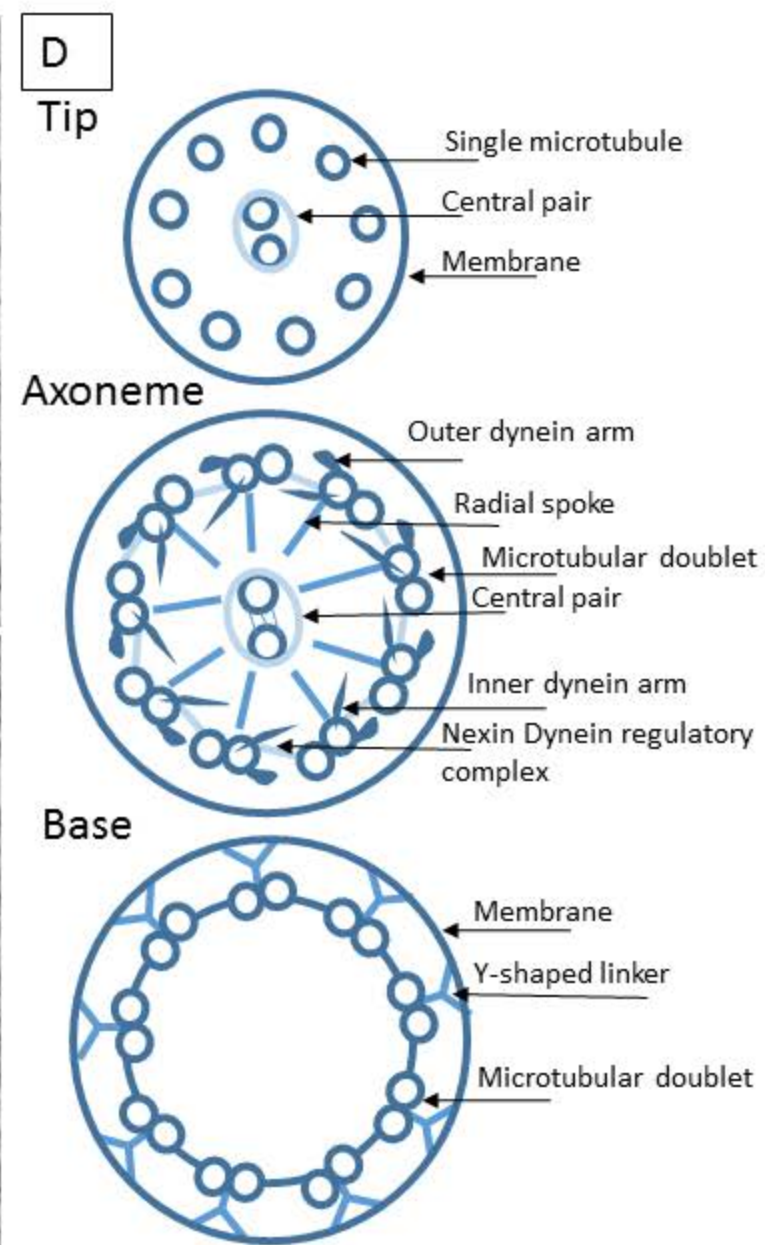

Figure 2: Normal ciliary ultrastructure

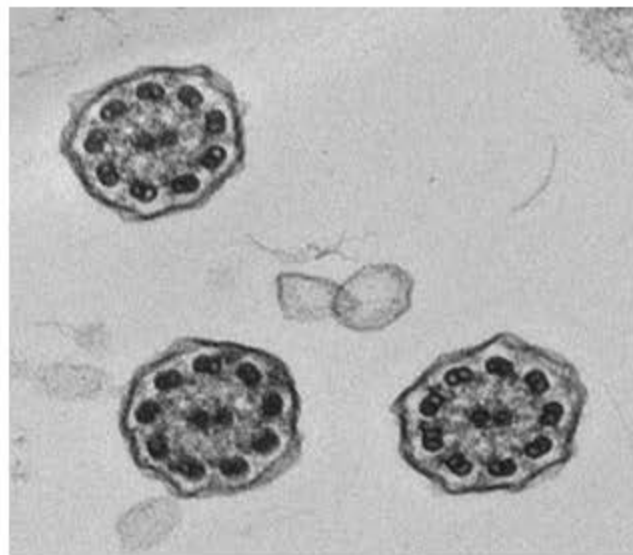

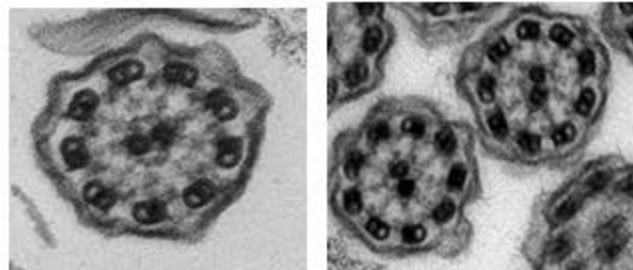

Outer dynein arm defect



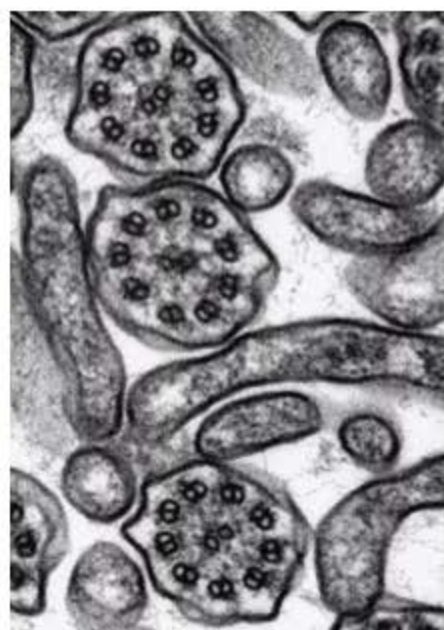

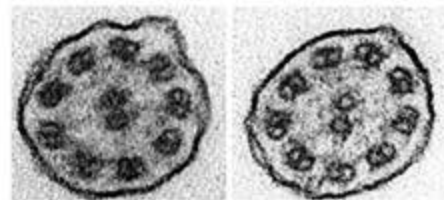

Outer and inner  
dynein arm defect



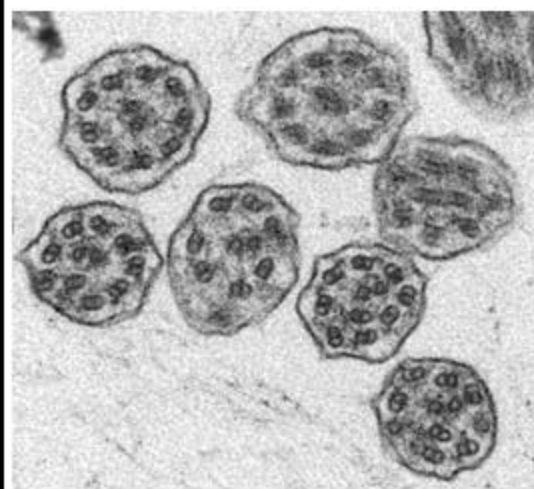

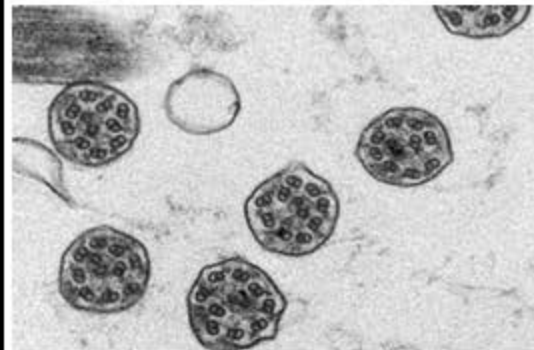

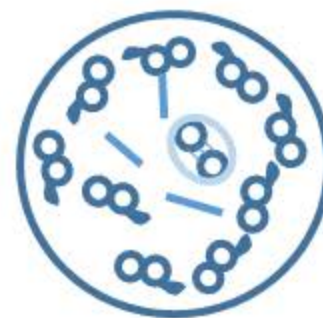

Microtubular  
disorganisation and inner  
dynein arm defect