

University of Dundee

## Lesion compression during light activation may improve efficacy of photodynamic treatment of basal cell carcinoma

Stephens, R.; Holmes, J.; Eadie, E.

*Published in:*

Journal of the European Academy of Dermatology and Venereology

*DOI:*

[10.1111/jdv.16503](https://doi.org/10.1111/jdv.16503)

*Publication date:*

2020

*Document Version*

Peer reviewed version

[Link to publication in Discovery Research Portal](#)

*Citation for published version (APA):*

Stephens, R., Holmes, J., & Eadie, E. (2020). Lesion compression during light activation may improve efficacy of photodynamic treatment of basal cell carcinoma: Preliminary results and rationale. *Journal of the European Academy of Dermatology and Venereology*, 34(10), e628-e630. <https://doi.org/10.1111/jdv.16503>

### General rights

Copyright and moral rights for the publications made accessible in Discovery Research Portal are retained by the authors and/or other copyright owners and it is a condition of accessing publications that users recognise and abide by the legal requirements associated with these rights.

- Users may download and print one copy of any publication from Discovery Research Portal for the purpose of private study or research.
- You may not further distribute the material or use it for any profit-making activity or commercial gain.
- You may freely distribute the URL identifying the publication in the public portal.

### Take down policy

If you believe that this document breaches copyright please contact us providing details, and we will remove access to the work immediately and investigate your claim.

DR. ROBERT STEPHENS (Orcid ID : 0000-0002-7510-1143)

DR. EWAN EADIE (Orcid ID : 0000-0002-7824-5580)

Article type : Letter to Editor

**LESION COMPRESSION DURING LIGHT ACTIVATION MAY IMPROVE EFFICACY OF PHOTODYNAMIC TREATMENT (PDT) OF BASAL CELL CARCINOMA (BCC): PRELIMINARY RESULTS AND RATIONALE.**

**Key words:** Photodynamic therapy, BCC, IPL, haemoglobin, optical-coherence-tomography (OCT), compression.

**Manuscript word count:** 598    **Table and Figure count:** 2

**R. Stephens<sup>1</sup>, J. Holmes<sup>2</sup>, E. Eadie<sup>3</sup>**

<sup>1</sup>North West Sydney Dermatology & Laser, Sydney, NSW, Australia

<sup>2</sup>Michelson Diagnostics Ltd, Maidstone, Kent, UK

<sup>3</sup> Photobiology Unit, Ninewells Hospital and Medical School, Dundee, UK

Research was conducted at North West Sydney Dermatology & Laser, Sydney, NSW 2155, AUSTRALIA

**Corresponding Author:**

Dr Robert Stephens FACD

This article has been accepted for publication and undergone full peer review but has not been through the copyediting, typesetting, pagination and proofreading process, which may lead to differences between this version and the [Version of Record](#). Please cite this article as [doi: 10.1111/JDV.16503](https://doi.org/10.1111/JDV.16503)

This article is protected by copyright. All rights reserved

North West Sydney Dermatology, Suite 1, 40 Panmure St, Rouse Hill, Sydney, NSW 2155,  
AUSTRALIA

ORCID: 0000-0002-7510-1143

Email: rbhstephens@gmail.com

Telephone: +61 (0)412001625

Fax: +61 2 8883 1037

No funding was received for this work.

RS states no conflict of interest.

JH is a shareholder and employee of Michelson Diagnostics Ltd which manufactures the VivoSight OCT imaging device used to assess and monitor BCC lesions.

EE has received travel and conferences expenses from Galderma.

Roozeboom et al<sup>1</sup> reported high recurrence rates at 3 years for photodynamically-treated superficial-BCCs, particularly on the head and neck of younger patients. Vasculature within the dermis is more prominent in these areas<sup>2</sup> and flushing is more noticeable when lesions on faces are treated (personal observation) (Fig.1). Therefore, we hypothesize that haemoglobin may be interfering with treatment.

We present PDT of BCCs using methylaminolevulinic-acid (MAL) cream with a modified protocol. Activation is performed in 2 phases; a first-phase using 630nm red-light (*Aktelite CL16, Galderma, Sweden*) immediately followed by a second-phase using intense-pulsed-light (IPL) (*BBL, Sciton, Ca, USA*) with long-pulsed, non-thermal settings and applied with compression to the lesion to blanch the skin. Fig.1 shows typical blanching from compression.

Thirty-six BCCs from 35 patients (age range; 26 - 80, mean; 54) up to a thickness of 2mm have been treated in a 24-month period. Clinical diagnosis of BCC has been supported by

histopathology (17 tumours) and/or optical-coherence-tomography (OCT) (*VivoSight, Michelson Diagnostics, UK*) (23 tumours). Eighteen tumours were nodular, 17 tumours were superficial, and 1 tumour was morphoeic. Twenty-two of 36 tumours were located on the face including 17 tumours within the “H-zone”. The MAL incubation time was 3 hours and a maximum of 2 treatments have been performed. Lesions were gently curetted prior to treatment in order to remove scale but aiming not to draw blood. Typical fluence per treatment consisted of 37.5Jcm<sup>-2</sup> *Aktilite* followed by 30Jcm<sup>-2</sup> *BBL* (2 passes, 15Jcm<sup>-2</sup> per pass) or 22.5Jcm<sup>-2</sup> *Aktilite* followed by 45Jcm<sup>-2</sup> *BBL* (3 passes, 15Jcm<sup>-2</sup> per pass). The 560nm cut-off filter was used in 34/36 tumours. The 515nm cut-off filter was used in 2/36 tumours. The follow-up period has been 3-24 months (mean: 10 months).

There has been no clinical and/or OCT evidence of recurrence in 35 of 36 tumours. The lesion that did not clear completely was a cryotherapy-recurrent 4cm diameter nodular tumour on a forearm. At follow-up 3 months later, a 4mm nodular focus of tumour remained and this was simply excised. The remaining tumour area was clear both clinically and on OCT-scanning. The low rate of incomplete clearance using this modified protocol, on this limited sample where 50% of tumours were nodular, is encouraging.

Successful PDT depends on adequate presence of photosensitiser, light and oxygen to tumour. Oxygen is consumed during the activation process and is displaced from haemoglobin. This results in significant production of deoxyhaemoglobin<sup>3,4</sup>, which absorbs 630nm light far more strongly than oxyhaemoglobin.<sup>5</sup> It is therefore plausible that during photodynamic-activation of BCC, the peritumour stroma becomes perfused with blood (flushing) that has a high concentration of deoxy-Hb, interfering with the passage of light to tumour. Removing haemoglobin will mean more light reaches tumour; enhanced optical scattering from dermal collagen may be fundamental in this regard<sup>6</sup>. In our protocol, firm pressure on the IPL-head squeezes out blood from dermal-vessels. Firm pressure may also shorten the pathlength for the activating-light, as BCCs are often gelatinous - this is evident as liquefactive-necrosis on OCT-imaging (Fig.2).

Our experience with the *Sciton* IPL is that pulse-durations of 200ms or longer are without risk of thermal-effects when paired with fluences of up to 15J with each pass (on untanned skin). Oxygen shortfall should not be an issue when IPL is used for second-phase treatment as reactive

hyperaemia following red-light activation, together with Hb-oxygen dissociation from heat that is generated<sup>7,8</sup>, should compensate for oxygen that is photochemically-consumed. Compression removes haemoglobin but not the dissociated “free” oxygen.

Treatment of BCCs with a 2-phased PDT compression protocol shows encouraging results. Further research is warranted to confirm our findings and to separate the possible mechanisms involved.

## FIGURE LEGENDS

### **Figure 1. Nodular BCC undergoing PDT on the nose. Flushing & blanching.**

The tumour is compressed using the back surface of a curette. (a) Blanching is demonstrated surrounding the curette. (b) The curette is quickly released revealing the blanched tumour. (c) Re-perfused tumour is evident.

The images also demonstrate flushing following 5-minutes ( $22.5\text{Jcm}^{-2}$ ) red-light activation.

### **Figure 2. OCT image of a deformable nodular BCC.**

Image size 6 mm x 2 mm. Arrow shows 1 mm depth extent of BCC. (a) Black area: Necrotic liquid core of tumour (b) Lighter band under BCC nodule: collagen-rich normal dermis which is strongly optically scattering.

## ACKNOWLEDGEMENTS

The patients in this manuscript have given written informed consent to publication of their case details.

## REFERENCES

1. Roozeboom MH, Arits AHMM, Mosterd K, et al. Three-Year Follow-Up Results of Photodynamic Therapy vs. Imiquimod vs. Fluorouracil for Treatment of Superficial Basal Cell Carcinoma: A Single-Blind, Noninferiority, Randomized Controlled Trial *Journal of Investigative Dermatology*, Volume 136, Issue 8, 1568 - 1574
2. Pasyk KA, Thomas SV, Hassett CA, Cherry GW, Faller R. Regional differences in capillary density of the normal human dermis. *Plast Reconstr Surg*. 1989 Jun;83(6):939-45; discussion 946-7.
3. Douplik A, Strattonnikov AA, Loschenov V, et al. (2000). Study of photodynamic reactions in human blood. *Journal of Biomedical Optics* Jul;5(3):338-49.
4. Woodhams J, MacRobert A, Bown SG. (2008). The role of oxygen monitoring during photodynamic therapy and its potential for treatment dosimetry. *Photochemical &*

*photobiological sciences*: Official journal of the European Photochemistry Association and the European Society for Photobiology. 6. 1246-56.

5. Mitra S, Foster TH. Carbogen breathing significantly enhances the penetration of red light in murine tumours in vivo. *Phys Med Biol*. 2004 May 21;49(10):1891-904.
6. Anderson RR, Parrish JA. The optics of human skin. *J Invest Dermatol*. 1981 Jul;77(1):13-9.
7. Orenstein A, Kostenich G, Tsur H, Kogan L, Malik Z. Temperature monitoring during photodynamic therapy of skin tumors with topical 5-aminolevulinic acid application. *Cancer Lett*. 1995 Jul 13;93(2):227-32.
8. Walsh, Timothy & Saleh, Ezz-El-Din. (2006). Anaemia during critical illness. *British journal of anaesthesia*. 97. 278-91.



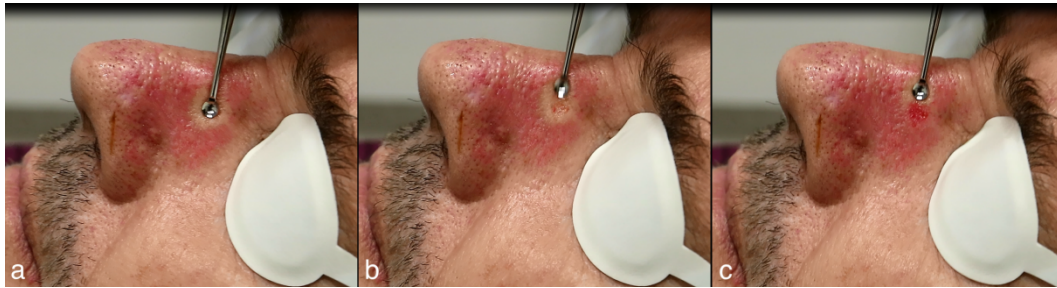

jdvd\_16503\_f1.tiff





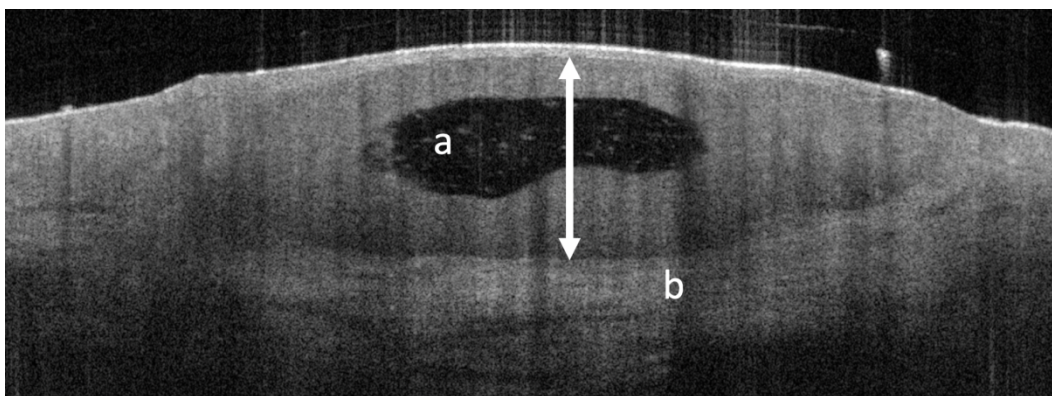

jdV\_16503\_f2.tiff