

University of Dundee

## Plasma fibroblast skin tightening treatment resulting in bilateral chemical eye injury secondary to EMLA cream

Patel, Sirjhun; Shamdas, Mohith; Cobb, Caroline

*Published in:*  
BMC Ophthalmology

*DOI:*  
[10.1186/s12886-020-01613-8](https://doi.org/10.1186/s12886-020-01613-8)

*Publication date:*  
2020

*Licence:*  
CC BY

*Document Version*  
Publisher's PDF, also known as Version of record

[Link to publication in Discovery Research Portal](#)

### *Citation for published version (APA):*

Patel, S., Shamdas, M., & Cobb, C. (2020). Plasma fibroblast skin tightening treatment resulting in bilateral chemical eye injury secondary to EMLA cream: a case report. *BMC Ophthalmology*, 20, [342].  
<https://doi.org/10.1186/s12886-020-01613-8>

### **General rights**

Copyright and moral rights for the publications made accessible in Discovery Research Portal are retained by the authors and/or other copyright owners and it is a condition of accessing publications that users recognise and abide by the legal requirements associated with these rights.

- Users may download and print one copy of any publication from Discovery Research Portal for the purpose of private study or research.
- You may not further distribute the material or use it for any profit-making activity or commercial gain.
- You may freely distribute the URL identifying the publication in the public portal.

### **Take down policy**

If you believe that this document breaches copyright please contact us providing details, and we will remove access to the work immediately and investigate your claim.

CASE REPORT

Open Access



# Plasma fibroblast skin tightening treatment resulting in bilateral chemical eye injury secondary to EMLA cream: a case report

Sirjhun Patel<sup>1,2\*</sup> , Mohith Shamdas<sup>1,2</sup> and Caroline Cobb<sup>1,2</sup>

## Abstract

**Background:** Plasma fibroblast skin tightening treatment is a relatively novel and growing minimally invasive aesthetic skin procedure. The treatment claims to rejuvenate skin by improving facial lines, wrinkles and skin pigmentation associated with photo-ageing. The skin is often anaesthetised prior to the procedure with topical creams such as EMLA (Eutectic mixture of local anaesthetics). We present the first case of bilateral chemical eye injury following plasma fibroblast skin tightening treatment secondary to EMLA cream. EMLA cream was inadvertently administered to both eyes in preparation for the treatment.

**Case presentation:** A patient was referred from the emergency department to a tertiary ophthalmology centre with bilateral exquisite eye pain, inability to open the eyes, photosensitivity and reduced vision. She underwent cosmetic plasma fibroblast skin tightening treatment at her local salon four hours earlier. She was found to have bilateral alkali chemical eye injuries with significant diffuse corneal epithelial loss. The injury was thought to be caused by inadvertent ocular exposure to EMLA cream, which was used in preparation for the plasma fibroblast skin tightening treatment. She was treated with topical antibiotics and achieved satisfactory recovery.

**Conclusion:** This case report highlights a possible complication following plasma fibroblast skin tightening treatment. We lay emphasis on the importance identifying chemical injury and recommend that medication attention should be sought if there is any concern.

**Keywords:** Chemical eye injury, EMLA cream, Plasma fibroblast skin tightening, Case report

## Background

Demand for minimally-invasive aesthetic skin procedures has spawned a number of treatment modalities for skin regeneration and its rejuvenation. Touted as a technique for 'non-surgical blepharoplasty', plasma skin regeneration is gaining popularity as a high-street aesthetic procedure. This non-invasive procedure is especially used in the treatment of mild upper dermatochalasis and lower eyelid lines and wrinkles. It is also known as 'fibroblast skin tightening' or 'plasma pen'. The exact

mechanism of its action is debated. An ultra-high-frequency generator ionises inert atmospheric nitrogen into an active plasma that delivers controlled thermal energy to the skin via a handpiece [1]. The thermal energy is believed to remove old photodamaged epidermal cells, and stimulate fibroblast activity and collagen growth within the upper dermis [2]. Temporary hyperpigmentation is often reported in the immediate post-procedural period, particularly with higher energy level treatments [3]. The skin is commonly prepared with a topical anaesthetic creams such as EMLA (Eutectic mixture of local anaesthetics).

Lidocaine with prilocaine 5% cream is commonly known by the trade name EMLA cream, which is an

\* Correspondence: [sirjhunpatel@nhs.net](mailto:sirjhunpatel@nhs.net)

<sup>1</sup>Department of Ophthalmology, Ninewells Hospital and Medical School Dundee, Dundee DD1 9SY, UK

<sup>2</sup>Department of Ophthalmology, University of Dundee, Dundee, UK



© The Author(s). 2020 **Open Access** This article is licensed under a Creative Commons Attribution 4.0 International License, which permits use, sharing, adaptation, distribution and reproduction in any medium or format, as long as you give appropriate credit to the original author(s) and the source, provide a link to the Creative Commons licence, and indicate if changes were made. The images or other third party material in this article are included in the article's Creative Commons licence, unless indicated otherwise in a credit line to the material. If material is not included in the article's Creative Commons licence and your intended use is not permitted by statutory regulation or exceeds the permitted use, you will need to obtain permission directly from the copyright holder. To view a copy of this licence, visit <http://creativecommons.org/licenses/by/4.0/>. The Creative Commons Public Domain Dedication waiver (<http://creativecommons.org/publicdomain/zero/1.0/>) applies to the data made available in this article, unless otherwise stated in a credit line to the data.

abbreviation for 'eutectic mixture of local anaesthetics'. Each gram of cream contains 25 mg lidocaine, 25 mg prilocaine, macroglycerol hydroxystearate, carbopol 974P, sodium hydroxide and purified water [4]. It is local anaesthetic cream that is used commonly to anaesthetise the skin. Sodium hydroxide gives EMLA cream an alkaline pH of 9, which allows for penetration of anaesthetic agents. It is currently available to buy without a prescription from pharmacies in the UK. Alkali agents are lipophilic and penetrate the eye more rapidly than acids. Alkali chemicals penetrate cell membranes through saponification and denature the collagen matrix of the cornea [5]. The damaged tissues can undertake liquefaction necrosis and secrete proteolytic enzymes which can lead to a cascade of further damage.

EMLA cream is very well known to cause corneal chemical alkaline burns from inadvertent exposure [6, 7]. Children have shown features of alkali eye injury from EMLA cream after small amounts of the substance has been self-applied accidentally [8].

This case report describes the first case of bilateral chemical eye injury caused from the plasma fibroblast skin tightening procedure. EMLA cream was inadvertently administered to both eyes in preparation for treatment.

### Case presentation

A 60 year old caucasian female underwent cosmetic fibroblast skin tightening treatment around both her eyelids at her local salon. She recalls some of the EMLA cream (used as a topical anaesthetic) inadvertently seeping into both her eyes during preparation for the treatment. She experienced some initial discomfort, but recalls it subsided and proceeded to have the fibroblast treatment.

She presented approximately four hours later to the emergency department with acute, bilateral, red, painful, photophobic eyes with reduced vision and periorbital swelling. She was referred as an emergency to ophthalmology with bilateral corneal injuries.

Her visual acuity on initial examination was 6/12 right and 6/24 left. Examination was very difficult as she was extremely photophobic and rated the pain as 10/10 on the pain scale. pH was 7–8 in both eyes measured with litmus paper.

On examination she was found to have bilateral diffuse corneal epithelial loss affecting approximately 80% of both corneas. These findings were consistent with a bilateral corneal chemical alkaline injury. She also displayed marked periorbital oedema with multiple dot burn lesions on her skin secondary to the plasma fibroblast treatment itself (Figs. 1 and 2).



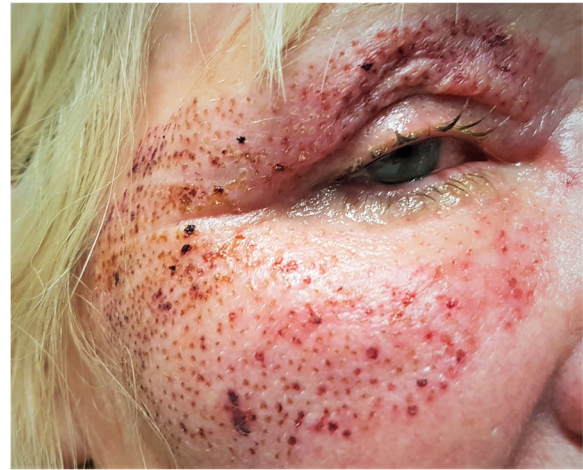

**Fig. 1** Bilateral periorbital oedema with multiple dot burn lesions on her skin secondary to the plasma fibroblast skin tightening treatment

The patient was treated with topical chloramphenicol 1% ointment every 2 h for both eyes, topical cyclopentolate 1% and wore soft eye pads over her eyes overnight for comfort. After day 1 of treatment, she was switched to preservative free chloramphenicol 0.5% eye drops 4 times a day to both eyes and chloramphenicol ointment once at night.

On day 5, the patient was prescribed preservative-free sodium hyaluronate 0.2% lubricating eye drops for use during the day and a paraffin-based ointment for use at night.



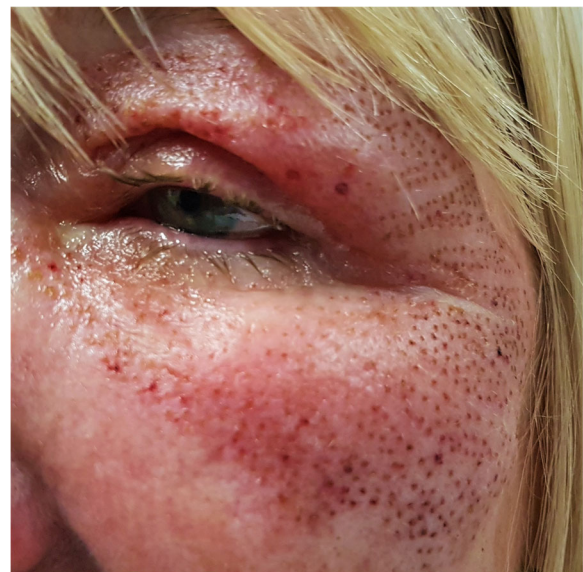

**Fig. 2** Bilateral periorbital oedema with multiple dot burn lesions on her skin secondary to the plasma fibroblast skin tightening treatment



The patient had a visual acuity was 6/18 in both eyes on review the following day. The patient was less photophobic and fluorescein examination showed bilateral resolving epithelial defects. After day 1 of treatment the right eye still had a large epithelial defect (Fig. 3). Figure 3 shows a large 4.3 mm by 6 mm epithelial defect in the right eye with 1% fluorescein illuminated with a cobalt blue filter.

On day 5 follow up, the corneal epithelial defects were mostly resolved with only a few diffuse punctate epithelial erosions seen with fluorescein in both eyes. The patient reported symptoms of dry eye and mild photophobia. Visual acuity returned to 6/6 in both eyes.

On day 25 of follow up the patient reported only very mild dry eye symptoms and the ocular surface had returned to normal in both eyes (Figs. 4 and 5). The patient was advised that she is at risk of developing bilateral corneal recurrent erosion syndrome.

### Discussion and conclusions

From this case we can infer that the patient sustained a chemical eye injury secondary to inadvertent EMLA cream instillation to the eyes in preparation for her plasma fibroblast skin tightening treatment.

This case exhibits a delayed presentation of pain. The patient felt an initial irritation from the EMLA cream but this later subsided. She presented with painful eyes approximately four hours after her treatment at the salon. This is due to the anaesthetic effect of EMLA cream on the ocular surface. This masking property of topical anaesthetics makes it dangerous if not used appropriately. There is a case report of a patient presenting with eye symptoms as delayed as the following day after inadvertent exposure to EMLA cream during skin treatment [9].



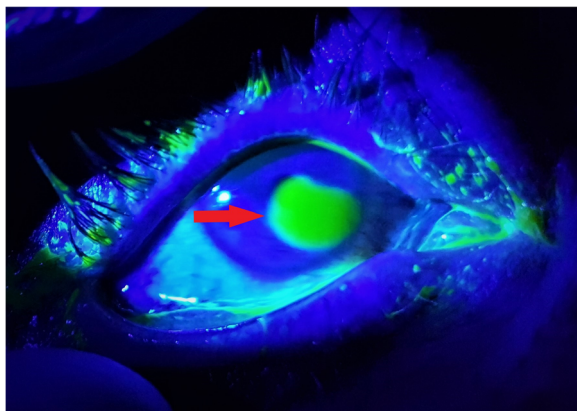

**Fig. 3** Anterior segment view of the right eye illuminated with a cobalt blue filter. Red arrow: A large 4.3 mm × 6 mm corneal epithelial defect visible with 1% fluorescein



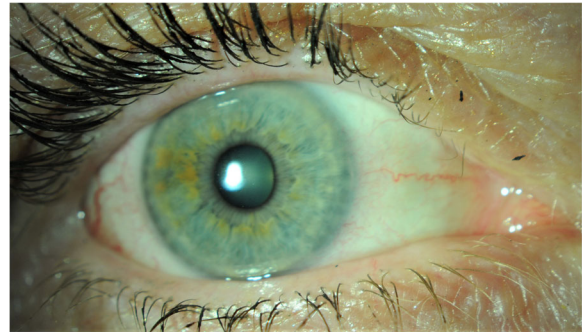

**Fig. 4** Pictures of the patients right and left ocular surface on day 25 of follow up

In this case, the pain settling proved to be inappropriately reassuring for both the patient and the practitioner administering the skin treatment. Immediate ocular surface irrigation was not commenced at the salon. Rather, the occlusive effect of the patient closing her eyes may have resulted in retention of EMLA cream over the ocular surface for the duration of the treatment. We can assume that the chemical injury to the ocular surface was intensified because of this. The practitioner administering the local anaesthetic claimed that she was unaware of the nature of EMLA cream and that this information was not included in her training. Considerable caution should be taken when applying EMLA cream to the periocular skin as there is a risk of migration of the anaesthetic to the ocular surface. There is also a possibility of drug permeation through the skin of the eyelid which could result in drug delivery to the conjunctiva and other ocular tissues [10].

If EMLA cream comes into contact with the ocular surface it is recommended to immediately irrigate the eye with luke warm water or salt solution [4]. As topical anaesthetics on the ocular surface can initially mask symptoms – we recommend abandoning any skin



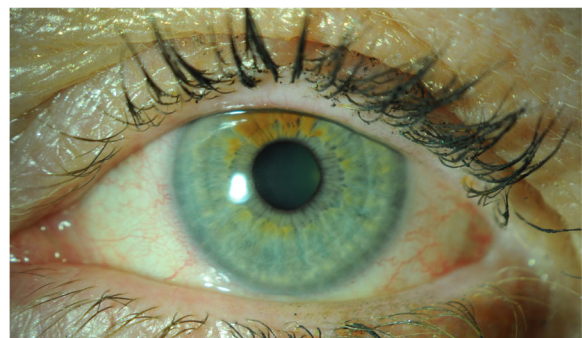

**Fig. 5** Pictures of the patients right and left ocular surface on day 25 of follow up

procedures until an appropriate assessment has been made and sensation returns. If the eye is showing any signs of irritation we recommend a low threshold to seek advice from a trained medical clinician. Urgent attention should be sought if there is any concern of chemical eye injury. pH should be checked and copious irrigation commenced without delay.

#### Abbreviation

EMA: Eutectic mixture of local anaesthetics

#### Acknowledgements

Not applicable.

#### Authors' contributions

SP wrote the majority of the manuscript with support from MS. CC reviewed the manuscript. All authors have read and approved the manuscript.

#### Funding

The authors have not declared a specific grant for this research from any funding agency in the public, commercial or not-for-profit sectors.

#### Availability of data and materials

Not applicable.

#### Ethics approval and consent to participate

Full written consent has been obtained from the patient. The patient has approved the figures used and is aware that some features may be identifiable.

#### Consent for publication

Written informed consent was obtained from the patient for publication of this Case report and any accompanying images. A copy of the written consent is available for review by the Editor of this journal.

#### Competing interests

No competing interests to declare.

Received: 17 October 2019 Accepted: 17 August 2020

Published online: 24 August 2020

#### References

1. Elsaie ML, Kammer JN. Evaluation of plasma skin regeneration technology for cutaneous remodeling. *J Cosmet Dermatol*. 2008;7:309–11.
2. Loesch MM, Somani A-K, Kingsley MM, et al. Skin resurfacing procedures: new and emerging options. *Clin Cosmet Investig Dermatol*. 2014;7:231–41.
3. Bogle MA. Plasma skin regeneration technology. *Skin Therapy Lett*. 2006;11:7–9.
4. [Medicines.org.uk](https://www.medicines.org.uk) (2019) EMLA Cream 5% (for 5 g and pre-medication packs) Summary of Product Characteristics (SmPC) – (eMC). [online] <https://www.medicines.org.uk/emc/product/871/smpc> [Accessed on 06/07/2019].
5. Singh P, Tyagi M, Kumar Y, Gupta KK, Sharma PD. Ocular chemical injuries and their management. *Oman J Ophthalmol*. 2013;6(2):83–6.
6. Eaglstein F. Chemical injury to the eye from EMLA cream during erbium laser resurfacing. *Dermatol Surg*. 1999;25(7):590–1.
7. Shin JH, Chung JK. A Case of Keratoconjunctival Chemical Injury from a Topical Anesthetic Ointment *J Korean Ophthalmol Soc* 2012;53(7):1030–1034.
8. Brahma AK, Inkster C. Alkaline chemical ocular injury from Emla cream. *Eye*. 1995;9(5):658–9.
9. Joseph R, McKinlay, Elizabeth Hofmeister; E Victor Ross; et al. Waine MacAllister EMLA Cream-Induced Eye Injury *Arch Dermatol* 1999;135(7): 855–856.
10. See GL, Sagesaka A, Sugawara S, Todo H, Sugibayashi K. Eyelid skin as a potential site for drug delivery to conjunctiva and ocular tissues. *Int J Pharm*. 2017;533(1):198–205.

#### Publisher's Note

Springer Nature remains neutral with regard to jurisdictional claims in published maps and institutional affiliations.

**Ready to submit your research? Choose BMC and benefit from:**

- fast, convenient online submission
- thorough peer review by experienced researchers in your field
- rapid publication on acceptance
- support for research data, including large and complex data types
- gold Open Access which fosters wider collaboration and increased citations
- maximum visibility for your research: over 100M website views per year

**At BMC, research is always in progress.**

Learn more [biomedcentral.com/submissions](https://biomedcentral.com/submissions)

